

TABLE OF CONTENTS

FROM THE EDITOR

The *Journal* at 80 years: 'Same as it ever was'—sort of 8

In the 1980s, the musical group Talking Heads sang, "You may ask yourself, How did I get here?"—an appropriate question as we begin our 80th year.

B.F. MANDELL



REVIEW

Managing bloodstream infections in patients who have short-term central venous catheters 10

Should a potentially infected catheter be removed?
Which empiric antibiotic therapy should be started?
And how should therapy be tailored to the specific pathogen?

N.P. O'GRADY AND D.S. CHERTOW

COMMENTARY

Series introduction: To better manage cancer symptoms 24

To keep our readers up to date on progress in palliative medicine, we are presenting a series of articles on the topic.

T. GILLIGAN



CANCER DIAGNOSIS AND MANAGEMENT

Symptom management: An important part of cancer care 25

In addition to diagnosing and managing the cancer itself, the physician's duty is also to recognize and effectively manage the many associated symptoms.

L.K. SHOEMAKER, B. ESTFAN, R. INDURU, AND T.D. WALSH

1-MINUTE CONSULT

Do patients with prosthetic joints require dental antimicrobial prophylaxis? 36

The authors contend that the available evidence does not support routine prophylaxis before dental procedures.

E.O. GOMEZ, D.R. OSMON, AND E.F. BERBARI

CONTINUED ON PAGE 6

CLEVELAND CLINIC JOURNAL OF MEDICINE

Online Features

Let us alert you to timely articles that appear in
***Cleveland Clinic Journal
of Medicine***

eTOCs is a free service that provides the Table of Contents or a notification of availability when new issues of ***Cleveland Clinic Journal of Medicine*** are published online

Sign up for
***Cleveland Clinic Journal
of Medicine*** eTOCs
(electronic Table of Contents)

To sign up, go to
www.ccm.org and click on
"E-MAIL ALERTS (FREE)"



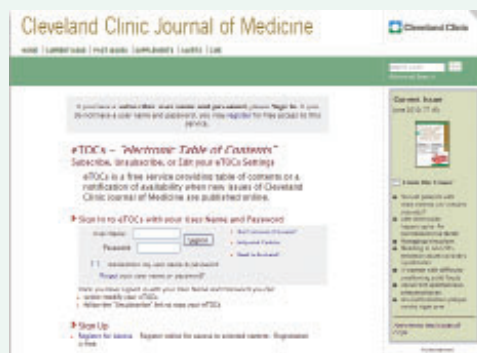

CONTINUED FROM PAGE 4



REVIEW



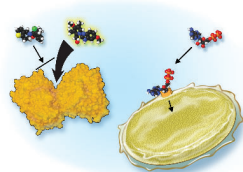

Proton pump inhibitor side effects and drug interactions: Much ado about nothing?

39

In general, the safety of this class of drugs has been excellent. However, epidemiologic studies have indicated risks that are biologically plausible.

R.D. MADANICK



REVIEW

Premenopausal osteoporosis, an overlooked consequence of anorexia nervosa

50

Particularly at risk are female athletes. The etiology is complex; the key treatment is to restore body weight.

K. TENG

IM BOARD REVIEW

A 31-year-old man with abdominal pain and a rectal nodule

59

He has had pain and diarrhea for 4 days. What is the likely cause?

J. CHU AND J.H. ISAACSON

DEPARTMENTS

CME Calendar

34

Directions for taking CME tests online

63

To receive CME credit, read any or all of the CME-certified articles in this issue (those that carry the CME logo), then go to www.ccjm.org to take the test for the article or articles you select. It should take up to 1 hour to complete the activity for each article.

Release date: January 1, 2011

Expiration date: December 31, 2011

UPCOMING FEATURES

- Treating hypertension: Is lower always better?
- Minimizing the risk of venous thromboembolism during air travel
- Update on HIV care
- Interpreting the estimated glomerular filtration rate in primary care
- Immune thrombocytopenia: No longer idiopathic, not always purpuric
- Malignant bowel obstruction: Individualized care necessary
- Meeting the health care needs of lesbian, gay, bisexual, and transgender patients
- Caring for VIPs: Nine principles



DEDICATED TO LIFELONG LEARNING
CLEVELAND CLINIC JOURNAL OF MEDICINE