

## Online Features

### Access

Cleveland Clinic Journal of Medicine content is readily available to all and is free of charge at [www.ccjm.org](http://www.ccjm.org). On your first visit, we will ask you to take a few minutes to register, but subsequent visits will be unencumbered except for an occasional request for your e-mail address when you visit using another device (eg, mobile phone, tablet).

### Services

- Navigate quickly to articles in current and past issues via links and pull-down menus on the home page. Use the search function to find a specific article, or browse by topic or article type.
- Continuing medical education activities are accessible from article links and from a CME section on the home page. Participation is free.
- Follow links on the site to news and interactive quizzes.
- Click on the PDF symbol at the bottom of any online article to read, download, or print the article in PDF format.

### Social Networking

To post a CCJM article to Facebook or Twitter, just click on the icon at the bottom of any online article.

[www.ccjm.org](http://www.ccjm.org)

JANUARY 2017

## TABLE OF CONTENTS

### FROM THE EDITOR .....

#### **A rose by any other name is still a rose, but why is it a rose? 11**

Christopher Columbus returned from the New World with a chronic illness, now believed to have been reactive arthritis.

B.F. MANDELL

### 1-MINUTE CONSULT .....

#### **What is the role of roflumilast in chronic obstructive pulmonary disease? 13**

It has been shown to reduce acute exacerbations in patients with severe disease.

C. LAU, A.C. MEHTA, AND U. HATİPOĞLU

### THE CLINICAL PICTURE .....

#### **Lymphoplasmacytic lymphoma presenting as retinal hemorrhage 20**

New-onset blurred vision should prompt a comprehensive history and physical examination.

J. MELENDEZ-ROSADO, S. SEARS, AND F. STANCAMPIANO

### THE CLINICAL PICTURE .....

#### **Erythematous patches with keratotic annular borders on the glans penis 23**

Reactive arthritis was diagnosed on the basis of urethritis, ocular symptoms, circinate balanitis, and sacroiliitis.

E. GÓMEZ-MOYANO, I. UREÑA-GARNICA, S. MANRIQUE-ARIJA, AND L.M. PEREZ-BELMONTE

### THE CLINICAL PICTURE .....

#### **Imaging suggestive, but symptoms atypical 25**

Pseudosubarachnoid hemorrhage is an artifact of CT imaging.

M. AFZALIMOGHADDAM, M. EDALATIFARD, S. FARAHMAND, S. BAGHERI-HARIRI, AND H. MIRFAZELIAN

### IM BOARD REVIEW .....

#### **A patient with altered mental status and an acid-base disturbance 27**

Acid-base disorders can be diagnosed and characterized using a systematic, five-step approach.

S. MANI AND G.W. RUTECKI



CONTINUED ON PAGE 10

CONTINUED FROM PAGE 7

**REVIEW** .....

**Fall risk and anticoagulation for atrial fibrillation in the elderly: A delicate balance** **35**

The decision-making process is complex and should be shared with the patient and the patient's family and caregivers.

T. HAGERTY AND M.W. RICH

**EDITORIAL** .....

**Whether to anticoagulate: Toward a more reasoned approach** **41**

The patient's life expectancy and personal preferences are important and affect the decision.

T.T. SUH

**CME CREDIT REVIEW** .....  
**Parsimonious blood use and lower transfusion triggers: What is the evidence?** **43**

Cumulative data have confirmed the safety of a conservative approach to transfusion.

M. AURON, M.Y. DURAN CASTILLO, AND A. KUMAR

**CME CREDIT REVIEW** .....  
**Benign prostatic hyperplasia: Evaluation and medical management in primary care** **53**

Effective medical therapy is available but underutilized in the primary care setting.

R. UNNIKRISHNAN, N. ALMASSI, AND K. FAREED



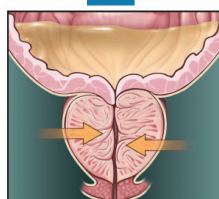

**CME CREDIT REVIEW** .....  
**Postexposure management of infectious diseases** **65**

People who have been exposed to an infectious disease should be evaluated promptly and systematically.

M.S. BADER, A. BROOKS, D.V. KELLY, AND J.A. SRIGLEY

**DEPARTMENTS** .....

**CME Calendar** **22**  
**CME Instructions** **Inside back cover**

# Upcoming Features

- **Statins and the frail elderly: When is it time to forgo?**
- **Vulvovaginitis: Not only infectious causes**
- **Staying afloat in a sea of information**
- **Thrombotic microangiopathies: Similar but different**
- **Urinary incontinence in women: A medical disorder**
- **Cardiopulmonary exercise testing: Available, clinically useful**
- **Can activity monitors detect sleep disorders?**
- **Female sexual dysfunction: Common and complex**

