

TABLE OF CONTENTS

FROM THE EDITOR	
A sneaky vascular disease	581
Cholesterol embolization syndrome may provide insights into atherosclerotic disease.	
Brian F. Mandell, MD, PhD	
THE CLINICAL PICTURE	
Verrucous plaques on the face, dysphagia, and limb weakness	587
An itchy bump on the upper lip rapidly grew and spread.	
Kerry Hennessy, MD; Mahmoud Shorman, MD, MHA	
THE CLINICAL PICTURE	
Miliary tuberculosis in a patient with end-stage liver disease	590
Chest radiography showed patchy left basilar consolidation with subtle, diffuse interstitial opacities.	
Victoria Poplin, MD; Brent Harbaugh, DO, MA; Matthias Salathe, MD; Nathan C. Bahr, MD, MA	
1-MINUTE CONSULT	
When is contrast needed for abdominal and pelvic CT?	595
The decision to use contrast depends on the diagnosis suspected.	
Mark Radetic, MD; Robert DeVita, MD; John Haaga, MD	
1-MINUTE CONSULT	
Should we give triple therapy to patients with atrial fibrillation after percutaneous intervention?	599
Triple therapy is aggressive and carries high risks of bleeding and death.	
Asim Kichloo, MD; Michael M. Aljadah, MD; Farah Wani, MD; Sindhura Ananthaneni, MD	
COMMENTARY	
Overcoming obesity: Weight-loss drugs are underused	602
Successful management of obesity requires a multifaceted approach.	
Amjad Kanj, MD, MPH, Diane Levine, MD, FACP	
SYMPTOMS TO DIAGNOSIS	
Peripheral artery disease and unusual skin findings	605
A 68-year-old man was admitted because of worsening skin problems in his legs.	
Aaron Andrew Heigaard Smith, MD; Erin Luxenberg, MD; Roberta Meyers, MD, MPH	

CONTINUED ON PAGE 580

CONTINUED FROM PAGE 578

REVIEW

Promoting resiliency in adolescents during a pandemic: A guide for clinicians and parents 613

Parents of adolescents may face unique challenges in helping their children navigate changes to their daily routine.

Ellen S. Rome, MD, MPH; Perry B. Dinardo, MA; Veronica E. Issac, MD



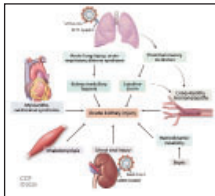

REVIEW

COVID-19 and the kidney 619

The kidney may be a target of SARS-CoV-2 infection.

Mohamed Hassanein, MD; Yeshwanter Radhakrishnan, MD; John Sedor, MD; Tushar Vachharajani, MD; Vidula T. Vachharajani, MD; Joshua Augustine, MD; Sevag Demirjian, MD; George Thomas, MD

REVIEW CME MOC

Hospital-acquired and ventilator-associated pneumonia: Diagnosis, management, and prevention 633

Better diagnosis, management, and prevention are needed.

Anita Rae Modi, MD; Christopher S. Kovacs, MD

LETTERS TO THE EDITOR

The R in PRES 584

Posterior reversible encephalopathy syndrome lacks universal diagnostic criteria.

Amado Jiménez-Ruiz, MD; Miguel García-Grimshaw, MD; Juan Andrés Calderón Martínez, MD; Isael Reyes-Melo, MD

LETTERS TO THE EDITOR

Trousseau sign and syndrome: Erroneous terms 585

Trousseau never described a constellation of symptoms in this disease.

Steven Yale, MD, MACP; Halil Tekiner, PhD; Joseph Mazza, MD; Eileen Scott Yale, MD

LETTERS TO THE EDITOR

Trousseau sign and syndrome: Erroneous terms. In reply 586

Trousseau sign should continue to be taught and recognized on physical examination.

Satish S. Maharaj, MD; Michael Omar, MBBS; Karan Seegobin, MBBS; Simone Chang, MBBS

DEPARTMENTS

CME Calendar 583

CME/MOC Instructions 640