

# TABLE OF CONTENTS

## FROM THE EDITOR

### Why we publish The Clinical Picture 69

Gout remains very common—and often undertreated.

Brian F. Mandell, MD, PhD

## THE CLINICAL PICTURE

### Cutaneous digital papules 73

Tophi in the finger pads call for aggressive urate-lowering therapy.

Hirofumi Yano, MD; Mitsuyo Kinjo, MD, MPH

## THE CLINICAL PICTURE

### Pacemaker lead-induced venous thoracic outlet syndrome 75

Acute arm swelling and pain after an airline flight and a missed anticoagulant dose.

Abhinav Sood, MBBS, MD; Daniel Benhuri, MD; Ujjwal Rastogi, MD; Ramesh M. Gowda, MD

## THE CLINICAL PICTURE

### Severe chemical pneumonitis from tetrahydrocannabinol 'vaping' and 'dabbing' 77

THC products have been implicated in an outbreak of lung injury.

Alisha Kamboj, MD, MBA; Tony Kamel, MD; Martin Burbank, MD; Melisa Esposito, MD; Russell Shaen Harvey, MD

## 1-MINUTE CONSULT

### How should you assess glycemic control if the hemoglobin A1c is inaccurate or uninterpretable? 81

Hemoglobin A1c is the standard but is not perfect. Alternatives are available.

Wendy O. Henderson, MD; Mary H. Parker, PharmD, FASHP, FCCP, BCPS, BCCP; Bryan C. Batch, MD, MHS

## SYMPTOMS TO DIAGNOSIS

### Severe thrombocytopenia in a patient with otherwise asymptomatic COVID-19 86

A young woman, seemingly healthy, presented with easy bruising.

Lauren M. Granat, DO, MS; Achintya D. Singh, MBBS, MD; Matthew Cortese, MD, MPH; Vicente Velez, MD, FACP, FHM; Alan Lichtin, MD

CONTINUED ON PAGE 68

CONTINUED FROM PAGE 66

**SYMPTOMS TO DIAGNOSIS** .....

**A 21-year-old woman with Ehlers-Danlos syndrome and persistent lightheadedness** **93**

She has a long history of lightheadedness upon standing, and it is getting worse.

Raed Qarajeh, MD; Laith A. Derbas, MD; Mouin Abdallah, MD, MSc; Faraz Kureshi, MD, MSc

**GUIDELINES TO PRACTICE** .....

**Reversal of direct oral anticoagulants: Highlights from the Anticoagulation Forum guideline** **98**

Clear instructions on how to manage DOAC-associated bleeding.

Haeshik S. Gorr, MD; Lucy Yun Lu, PharmD, MS; Eric Hung, PharmD, CACP, AE-C

**REVIEW** .....

**Oral immunotherapy: The answer to peanut allergy?** **104**

Gradually increasing doses of the allergen induces tolerance.

Rachel M. Whitsel, APRN; Jaclyn A. Bjelac, MD; Ahila Subramanian, MD; Alice E. W. Hoyt, MD; Sandra J. Hong, MD

**REVIEW** .....

**Cardiac surveillance for anti-HER2 chemotherapy** **110**

A more focused approach is advocated.

Patrick Collier, MD, PhD, FASE, FESC, FACC; Muzna Hussain, MD; Zoran B. Popovic, MD, PhD; Brian P. Griffin, MD

**REVIEW** ..... **CME** **MOC**

**Precision treatment for metastatic non-small cell lung cancer: A conceptual overview** **117**

Targeted therapy has revolutionized treatment of patients with advanced solid tumors.

Tristan Lee, MD; Jeffrey M. Clarke, MD; Deepali Jain, MD; Sendhilnathan Ramalingam, MD; Vishal Vashistha, MD



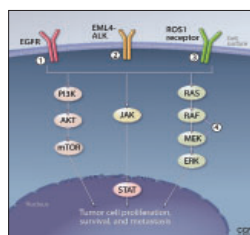

**DEPARTMENTS** .....

**CME Calendar** **71**

**2020 Reviewers** **80**

**CME/MOC Instructions** **128**