

TABLE OF CONTENTS

FROM THE EDITOR

The initial viral infection may be only part of the story 476

We clearly see that the coronavirus elicits syndromes far afield from respiratory tissues. But a virus eliciting effects seemingly distinct from the primary infection is nothing new.

Brian F. Mandell, MD, PhD

THE CLINICAL PICTURE

Abdominal pseudohernia due to herpes zoster 480

A 66-year-old man presents with bulging and persistent burning pain in the right abdominal side for 4 days.

Junki Mizumoto, MD

THE CLINICAL PICTURE

Leriche syndrome 482

Physical examination revealed pallor of the toes, cold extremities, dry skin, and absence of bilateral femoral pulses. The patient also disclosed erectile dysfunction.

Hiroki Matsuura, MD; Hiroyuki Honda, MD, PhD

THE CLINICAL PICTURE

Dermatomyositis-related interstitial lung disease mimicking COVID-19 pneumonia 484

A subtype of myositis with characteristic skin rashes and ulcers, amyopathic or hypomyopathic symptoms, and rapidly progressive ILD.

Satoshi Hayano, MD; Kenichiro Tokunaga, MD; Yusuke Imamura, MD; Hideto Oshikawa, MD

THE CLINICAL PICTURE

An uncommon cause of chest pain 487

Re-review of a “normal” chest radiograph provided valuable clues.

Salman Salahuddin, MD, DM, MRCP (UK)

CONTINUED ON PAGE 475

Upcoming Features

- Coronary microvascular dysfunction
- Ketogenic diets for type 1 diabetes
- COVID-19: Preparing for the next wave



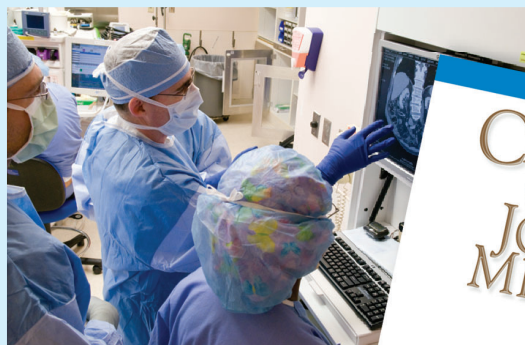

CONTINUED FROM PAGE 474

COMMENTARY

Teriparatide: Label changes and identifying patients for long-term use 489

The changes leave clinicians with the challenge of identifying appropriate patients.

Paul D. Miller, MD, HDSc (HON); E. Michael Lewiecki, MD; Kelly Krohn, MD; Elliott Schwartz, MD

SYMPTOMS TO DIAGNOSIS

CME MOC

An 86-year-old man with unexplained right-sided headache and vision loss 494

Steroid treatment for suspected giant cell arteritis brought no improvement in vision or headache severity.

Marc Ohlhausen, BS; Eden Bernstein, MD; Craig D. Nielsen, MD, FACP

REVIEW



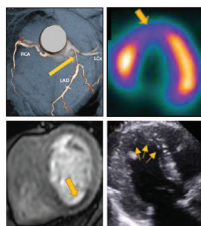

Stress testing and noninvasive coronary imaging: What's the best test for my patient? 502

A review of current tests, what they measure, their diagnostic and prognostic value, and their limitations.

Milad Matta, MD; Serge C. Harb, MD; Paul Cremer, MD; Rory Hachamovitch, MD, MSc; Chadi Ayoub, MD, PhD, FACC, FASE, FSCCT

REVIEW

Medical, ethical, and legal aspects of end-of-life dilemmas in the intensive care unit 516

Three hypothetical cases elucidate medical, ethical, and legal considerations in common end-of-life situations encountered in the ICU.

Jonathan Wiesen, MD; Christopher Donatelli, MD; Martin L. Smith, STD; Laurel Hyle, JD, MPH; Eduardo Mireles-Cabodevila, MD

DEPARTMENTS

CME calendar 478

CME/MOC instructions 528



**Visit WWW.CCJM.ORG
Test your knowledge
of clinical topics**

CLEVELAND
CLINIC
JOURNAL OF
MEDICINE