Hiroki Matsuura, MD

Department of General Internal Medicine, Okayama City Hospital, Okayama, Japan

Hiroyuki Honda, MD, PhD

Department of Diabetes, Okayama City Hospital, Okayama, Japan

Leriche syndrome

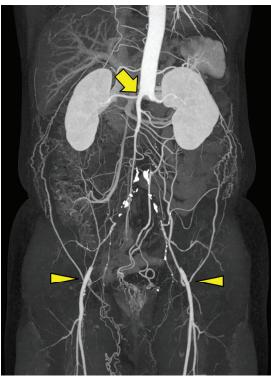

Figure 1. Abdominal contrast-enhanced computed tomography showed complete occlusion of the infrarenal abdominal aorta (arrow). The collateral pathways provided blood flow to both external iliac arteries (arrowheads).

53-YEAR-OLD MAN with a 2-month history A of progressive pain and intermittent claudication of both lower extremities presented to the outpatient clinic. He was a smoker and had untreated diabetes mellitus, but he had no previous cardiovascular or gastrointestinal problems. He also denied any drug misuse, lead poisoning, ergotism, or abdominal injury.

His vital signs were normal. Physical examination revealed pallor of his toes, cold

doi:10.3949/ccjm.88a.20179

extremities, dry skin, and absence of bilateral femoral pulses. He also disclosed that he had erectile dysfunction.

The ankle-brachial index was 0.28 on the right side and 0.47 on the left side, indicating severe bilateral vascular disease. Abdominal computed tomography with contrast enhancement revealed complete occlusion of the infrarenal abdominal aorta, with collateral pathways (Figure 1). Based on the clinical and radiographic findings, we made a diagnosis of aortoiliac occlusive disease, also called Leriche syndrome.

CLUES TO THE DIAGNOSIS

Leriche syndrome is a progressive disease that presents as a triad of claudication, erectile dysfunction, and decreased distal pulses. Risk factors are hypertension, diabetes mellitus, hyperlipidemia, and smoking. Some patients are asymptomatic because of sufficient collateral blood flow. Symptoms are often vague and include bilateral buttocks claudication, impotence, leg pain, pallor, and absent femoral pulses.

The differential diagnosis of Leriche syndrome includes abdominal aortic dissection. neuropathy, spinal canal stenosis, spinal disc herniation, and Guillain-Barré syndrome.1

Measuring the ankle-brachial index is a noninvasive and inexpensive part of the evaluation of suspected Leriche syndrome. Imaging with Doppler ultrasonography, aortic angiography, and computed tomographic angiography can aid in confirming the diagnosis and the location of stenosis.

TREATMENT

Treatments for Leriche syndrome are aortobifemoral bypass, aortoiliac endarterectomy, extra-anatomic bypass grafting, and endovascular bypass.²

The syndrome

of claudication.

presents

as a triad

erectile

dysfunction,

distal pulses

and decreased

Medical management to prevent progression of the disease should target hyperlipidemia, diabetes mellitus, and hyperglycemia, and smoking cessation is also important.³ Our patient quit smoking and was treated with aspirin and a statin.

REFERENCES

- Finsterer J, Stöllberger C, Mölzer G, Fischer H. A vascular cause of painful lumbar transverse syndrome. J Spinal Cord Med 2009; 32(5):587–590. doi:10.1080/10790268.2009.11754566
- Lee WJ, Cheng YZ, Lin HJ. Leriche syndrome. Int J Emerg Med 2008; 1(3):223. doi:10.1007/s12245-008-0039-x

Untreated Leriche syndrome is progressive and results in serious complications. Thus, early identification is essential.

DISCLOSURES

The authors report no relevant financial relationships which, in the context of their contributions, could be perceived as a potential conflict of interest.

 Santilli JD, Santilli SM. Chronic critical limb ischemia: diagnosis, treatment and prognosis. Am Fam Physician 1999; 59(7):1899–1908. pmid:10208708

Address: Hiroki Matsuura, MD, Department of General Internal Medicine, Okayama City Hospital, 3-20-1, Omote-cho, Kitanagase, Okayama-city, Okayama, 700-0962, Japan; superonewex0506@yahoo.co.jp