MANSOUR A. PARSI. MD

Center for Endoscopy and Pancreatobiliary Disorders, Digestive Disease Institute, Cleveland Clinic

The Clinical Picture

The Courvoisier sign

A 60-YEAR-OLD WOMAN has had jaundice, dark-colored urine, and light-colored stools for the past several days. She has no history of jaundice or gallstone disease.

With the exception of a palpable gallbladder, the physical examination of the abdomen is unremarkable. Computed tomography of the abdomen reveals a mass in the head of the pancreas, a dilated proximal biliary duct, and a severely distended and elongated gallbladder (FIGURE 1).

Over a century ago, Courvoisier observed that a palpable gallbladder in a patient with obstructive jaundice is often caused by a non-calculus abnormality of the biliary system, such as pancreatic cancer or cholangiocarcinoma, distal to the insertion of the cystic duct. ¹⁻⁴ He attributed his findings to a higher likelihood of fibrosis of the gallbladder, with stone disease rendering it less distensible. ⁴

Although often associated with malignancy, the Courvoisier sign can also be seen in benign processes causing obstruction of the common bile duct.⁵

For decades after its initial description, the Courvoisier sign was used as an important sign for the differential diagnosis of jaundice, but advances in diagnostic imaging have led to a more accurate and earlier diagnosis with less reliance on this sign. In this patient, tissue diagnosis confirmed a clinical suspicion of pancreatic adenocarcinoma.

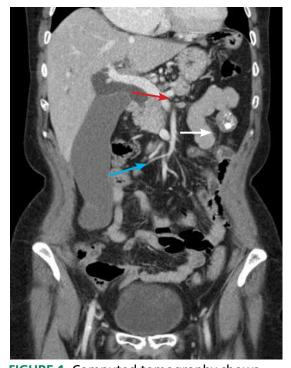

FIGURE 1. Computed tomography shows a pancreatic mass (white arrow) causing dilatation of the bile duct (red arrow) and a severely distended and elongated gall-bladder (blue arrow).

The Courvoisier sign is also seen in benign processes that obstruct the common bile duct

REFERENCE:

- Anonymous. Ludwig Courvoisier (1843–1918): Courvoisier's sign. JAMA 1968; 204:627.
- Chung RS. Pathogenesis of the "Courvoisier gallbladder." Dig Dis Sci 1983; 28:33–38.
- 3. Watts GT. Courvoisier's law. Lancet 1985; 2:1293–1294.
- Fitzgerald JE, White MJ, Lobo DN. Courvoisier's gallbladder: law or sign? World J Surg 2009; 33:886–891.
- 5. Parmar MS. Courvoisier's law. CMAJ 2003; 168:876–877.

ADDRESS: Mansour A. Parsi, MD, Center for Endoscopy and Pancreatobiliary Disorders, Digestive Disease Institute, A31, Cleveland Clinic, 9500 Euclid Avenue, Cleveland, OH 44195; e-mail parsim@ccf.org.