Table of Contents

FROM THE EDITOR

Fire, skin, and fat: Inflammation, psoriasis, and cardiovascular disease 376
The connection between psoriasis and atherosclerosis is not well understood, but we should be vigilant about cardiovascular risk factors in these patients.

B.F. MANDELL

COMMENTARY

The apples and oranges of cost-effectiveness 377
Cost-effectiveness analysis, our best tool for comparing apples and oranges, is itself a lot like apples and oranges.

V. PRASAD

THE CLINICAL PICTURE

Anemia, leukocytosis, abdominal pain, flushing, and bone and skin lesions 384
Physical examination revealed hepatosplenomegaly and an erythematous, maculopapular, confluent rash on the trunk. What is the most likely diagnosis?

I. ÁLVAREZ-TWOSE, S. VAÑÓ-GALVÁN, L. SANCHEZ-MUÑOZ, S. FERNANDEZ-ZAPARDIEL, AND L. ESCRIBANO

CME CREDIT MEDICAL GRAND ROUNDS

Acute community-acquired bacterial meningitis in adults: An evidence-based review 393
Can we rule it out based on the history and physical examination? Is lumbar puncture needed, and should computed tomography of the head be done first? Which drugs should we start empirically?

A. BHIMRAJ

CME CREDIT IM BOARD REVIEW

Sudden hypoxia during knee surgery 401
Fat embolism syndrome is an unpredictable condition with varied presentation.

U.A. GALWAY AND D. GUGLIOTTI

THE CLINICAL PICTURE

Superior vena cava syndrome 410
A 60-year-old man developed superior vena cava syndrome due to thrombosis of a central venous catheter used for dialysis.

K. SHAHEEN AND M.C. ALRAIES

CONTINUED ON PAGE 374

Cleveland Clinic Journal of Medicine

Online Features

Free e-mail alerts

To receive your free e-mail Table of Contents (eTOC) when a new issue of the *Cleveland Clinic Journal of Medicine* is released, just click on "Alerts" from any page at www.ccjm.org.

It is quick and easy. All you need is your e-mail address. No other registration information is required.

Social Networking

To post a *CCJM* article to Facebook or your favorite social networking site, just click on the icon at the bottom of any online article.

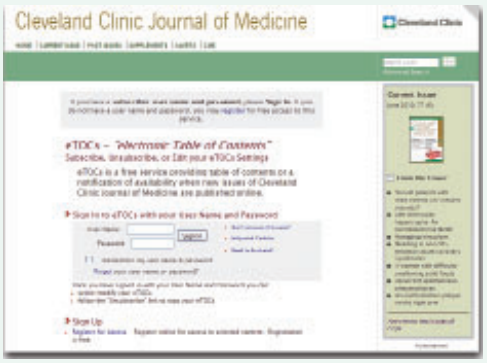

CONTINUED FROM PAGE 372

CME CREDIT REVIEW

Psoriasis: Evolving treatment for a complex disease 413

Although topical steroids and phototherapy are mainstays of treatment, biologic agents give new hope to patients with severe disease.

J. VILLASEÑOR-PARK, D. WHEELER, AND L. GRANDINETTI

THE CLINICAL PICTURE

A skin lesion after cardiac catheterization 424

Two days after coronary angiography, the patient developed pain, cyanosis, and lesions on the sole of his foot. What is the most likely diagnosis?

S. ARIAS-SANTIAGO, J. ANEIROS-FERNÁNDEZ, V. CARRIEL, J. ORGAZ-MOLINA, M. GONZÁLEZ-ANDRADES, A. BUENDÍA-EISMAN, AND M. ALAMINOS

CME CREDIT REVIEW

UV protection and sunscreens: What to tell patients 427

Some measures are straightforward, but sunscreens have been a source of confusion in their labeling and SPF ratings.

P.C. JOU, R.J. FELDMAN, AND K.J. TOMECKI

PATIENT INFORMATION

How to avoid damaging ultraviolet light 437

DEPARTMENTS

CME Calendar 438

Directions for taking CME tests online 439

To receive CME credit, read any or all of the CME-certified articles in this issue (those that carry the CME logo), then go to www.ccjm.org to take the test for the article or articles you select. It should take up to 1 hour to complete the activity for each article.
Release date: June 1, 2012
Expiration date: May 31, 2013

UPCOMING FEATURES
- Renal denervation: What role in treating resistant hypertension?
- Dengue fever: A reemerging concern for travelers
- Heart failure: Can left ventricular devices fill the transplant gap?
- Chronic kidney disease in African Americans: Earlier onset, faster course
- Genetic counselors: Our partners in personalized care
- Cellulitis and its mimics