

# TABLE OF CONTENTS

**FROM THE EDITOR** .....

**An uncommon syndrome makes us reflect on our approach to diagnosis** **609**

Antisynthetase syndrome reminds us to stay grounded in the fundamentals of clinical care: careful listening, purposeful examination, and directed use of tests.

B.F. MANDELL

**1-MINUTE CONSULT** .....

**Is anticoagulation appropriate for all patients with portal vein thrombosis?** **611**

No. The decision is complex and depends on whether the thrombosis is acute or chronic and on other factors.

B.D. CONFER, I. HANOUNEH, M. GOMES, AND M.C. ALRAIES

**COMMENTARY** .....

**The overdiagnosis of pneumonia** **616**

We are hospitalizing more patients with “pneumonia,” but it has not improved outcomes.

V. PRASAD

**EDITORIAL** .....

**Another perspective: Reducing the overtreatment of pneumonia** **619**

Needed are better and faster ways to diagnose pneumonia and find the cause.

T.M. FILE JR.

**THE CLINICAL PICTURE** .....

**Peripheral opacity on plain chest radiography** **621**

Sometimes, careful observation can detect unusual signs of a common and serious condition.

M.A.R. CHAMSI-PASHA, A.H. ALRAIYES, I. MAMOUN, AND M.C. ALRAIES



**CURRENT DRUG THERAPY** .....

**A practical approach to prescribing antidepressants** **625**

Although antidepressant drugs do not differ much in their efficacy, a particular drug may be a better choice in a given patient.

E. SHULTZ AND D.A. MALONE JR.

CONTINUED ON PAGE 608

# CLEVELAND CLINIC JOURNAL OF MEDICINE

## Online Features

### Free e-mail alerts

To receive your free e-mail Table of Contents (eTOC) when a new issue of the *Cleveland Clinic Journal of Medicine* is released, just click on “Alerts” from any page at [www.ccm.org](http://www.ccm.org).

It is quick and easy. All you need is your e-mail address. No other registration information is required.

### Social Networking

To post a *CCJM* article to Facebook or your favorite social networking site, just click on the icon at the bottom of any online article.



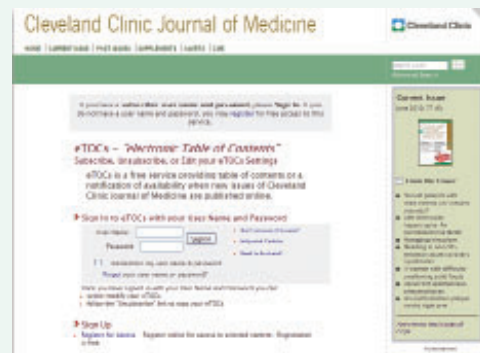

CONTINUED FROM PAGE 604

THE CLINICAL PICTURE.....

**More than skin-deep** 632

The patient had oral ulcers, a truncal rash, and blistering lesions on his hands, all of which had been getting worse for 9 months.

J.J. LIANG, S.F. CORDES, AND T. E. WITZIG

REVIEW.....



**The jugular venous pressure revisited** 638

Few physical findings are as useful but as undervalued as the estimation of the jugular venous pressure.

J.M.S. CHUA CHIACO, N.I. PARIKH, AND D.J. FERGUSSON



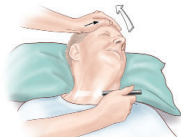

REVIEW.....



**Hepatocellular carcinoma: Options for diagnosing and managing a deadly disease** 645

Because early diagnosis improves the chances of survival, it is important to identify patients who would benefit from surveillance.

A.R. MURALI, C. ROMERO-MARRERO, F. AUCEJO, AND K.V.N. MENON

REVIEW.....



**Antisynthetase syndrome: Not just an inflammatory myopathy** 655

With its variety of clinical presentations, it should be in the differential diagnosis for patients with unexplained interstitial lung disease.

S. CHATTERJEE, R. PRAYSON, AND C. FARVER

DEPARTMENTS.....

**CME Calendar** 667

**Directions for taking CME tests online** 668

To receive CME credit, read any or all of the CME-certified articles in this issue (those that carry the CME logo), then go to [www.ccm.org](http://www.ccm.org) to take the test for the article or articles you select. It should take up to 1 hour to complete the activity for each article.

Release date: October 1, 2013

Expiration date: September 30, 2014

# UPCOMING FEATURES

- A new class of drugs for type 2 diabetes
- Dense breasts: What do we tell patients?
- Obesity in the elderly: Controversies, challenges
- Insomnia in cancer patients: Underrecognized, undertreated
- Myasthenia gravis: Newer therapies, sustained improvement
- Albuminuria: Whom to test, how to test, what to do
- How to spot heritable breast cancer
- How to manage insulin before surgery



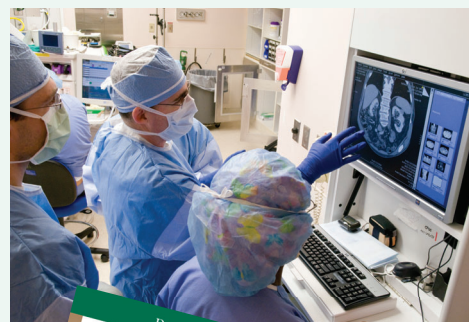

DEDICATED TO LIFELONG LEARNING  
CLEVELAND CLINIC JOURNAL OF MEDICINE