FEBRUARY 2020

Table of Contents

FROM THE EDITOR

The search for precision 71

The day may come soon when we get EMR alerts if we try to prescribe certain drugs to patients with certain gene variants.

Brian F. Mandell, MD, PhD

THE CLINICAL PICTURE

A young man with hypertension and hypokalemia 77

At presentation, his blood pressure was 184/154 mm Hg, and his serum potassium level was 3.1 mmol/L.

Zainah Chiko, BSHS; Mohamad Hanouneh, MD; C. John Sperati, MD, MHS

THE CLINICAL PICTURE

Sigmoid volvulus: Coffee bean sign, whirl sign 81

A 79-year-old man with cortical cerebellar atrophy presented with progressive abdominal distention and constipation.

Yusaku Kajihara, MD, FACP

SYMPTOMS TO DIAGNOSIS CME MOC

A cough that won't go away: Evaluation and treatment in 2 patients 83

Two patients present with similar symptoms, but different causes and treatment.

Maxwell Y. Lee, BS; Rachel M. Taliercio, DO; Michelle Adessa, MS, CCC-SLP; Claudio Milstein, PhD; Paul C. Bryson, MD

REVIEW CME MOC

Pharmacogenomics: An evolving clinical tool for precision medicine 91

More than 90% of patients are thought to carry at least 1 genetic variant that should prompt a change in dosing or medication.

Jennifer K. Hockings, PharmD, PhD; Amy L. Pasternak, PharmD; Angelika L. Erwin, MD, PhD; Neil T. Mason, MBA; Charis Eng, MD, PhD; J. Kevin Hicks, PharmD, PhD

CONTINUED ON PAGE 70

Cleveland Clinic Journal of Medicine

Online Features

Access

Cleveland Clinic Journal of Medicine content is readily available to all and is free of charge at **www.ccjm.org**.

Services

- Navigate quickly to articles in current and past issues via links and pull-down menus at the top of the home page. Use the search function to find a specific article, or browse by topic or article type.
- Continuing medical education and maintenance of certification activities are accessible from article links and from a CME/MOC pull-down menu on the home page. Participation is free.
- Follow links on the home page to a calendar of upcoming CME events.
- Click on the PDF symbol at the top of any online article to read, download, or print the article in PDF format.

Social Networking

To post a *CCJM* article to Facebook or Twitter, just click on the icon at the top of any online article.

www.ccjm.org

FEBRUARY 2020

CONTINUED FROM PAGE 68

REVIEW CME MOC

Type of diabetes mellitus: Does it matter to the clinician? 100

Understanding the many faces of diabetes can make a difference in how clinicians select glucose-lowering therapy.

Byron J. Hoogwerf, MD, FACP, FACE

REVIEW CME MOC

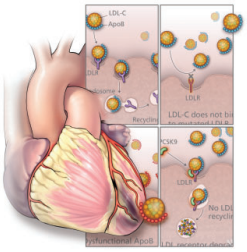

Familial hypercholesterolemia: Detect, treat, and ask about family 109

Patients can develop elevated LDL-C and atherosclerotic cardiovascular disease at a young age.

Nishant P. Shah, MD; Haitham M. Ahmed, MD, MPH; W.H. Wilson Tang, MD

LETTERS TO THE EDITOR

Barrett esophagus: Definition, treatment 75

To the Editor: Shih-Wei Lai, MD;

Reply: Tavankit Singh, MD; Vedha Sanghi, MD; Prashanthi N. Thota, MD, FACG

Flu vaccine and gout attacks 76

To the Editor: Shih-Wei Lai, MD

DEPARTMENTS

CME Calendar 74

Correction 79

The article, "Fever in a traveler returning from Ethiopia," by Ken Koon Wong, MD (Cleve Clin J Med 2020; 87(1):31–42; doi:10.3949/ccjm.87a.19017) contained an error in Table 7.

CME/MOC Instructions Inside back cover

Upcoming Features
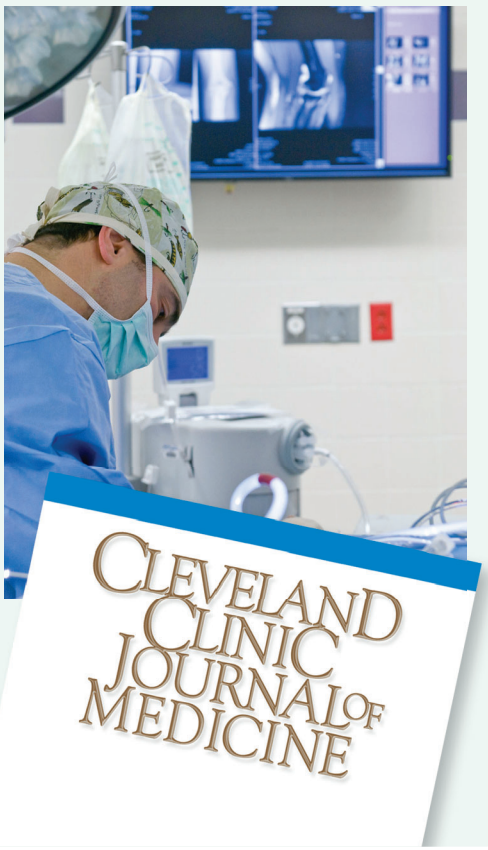
- Community-acquired pneumonia: Guide for the hospitalist
- Gastroenteritis gone rogue
- Acute megaloblastic anemia
- Preventing migraine: The old and the new
- Bronchoscopic lung reduction for emphysema
- DXA after menopause: To scan or not to scan?
- ACC/AHA guidelines for lipid management
- Steroid-induced bone loss: Review and insights