

#### Selena R. Pasadyn, BA Cleveland Clinic Lerner College of Medicine of Case Western Reserve University, Cleveland, OH

# Daniel Knabel, MD

Department of Pathology and Department of Dermatology, Cleveland Clinic

### Anthony P. Fernandez, MD. PhD

Co-Medical Director of Continuing Medical Education; W.D. Steck Chair of Clinical Dermatology: Director of Medical and Inpatient Dermatology; Departments of Dermatology and Pathology, Cleveland Clinic; Assistant Clinical Professor, Cleveland Clinic Lerner College of Medicine of Case Western Reserve University,

#### Christine B. Warren, MD, MS

Department of Dermatology, Cleveland Clinic; Clinical Assistant Professor, Cleveland Clinic Lerner College of Medicine of Case Western Reserve University, Cleveland, OH

# Cutaneous adverse effects of biologic medications

### **ABSTRACT**

Biologic therapies have become widely used but often cause cutaneous adverse effects. The authors discuss the cutaneous adverse effects of tumor necrosis factor (TNF) alpha inhibitors, epidermal growth factor receptor (EGFR) inhibitors, small-molecule tyrosine kinase inhibitors (TKIs), and cell surface-targeted monoclonal antibodies, including how to manage these reactions and when to refer to a dermatologist.

# KEY POINTS

TNF alpha inhibitors (infliximab, adalimumab, etanercept, certolizumab pegol, and golimumab) have been implicated in infusion and injection site reactions, infection, inflammatory dermatoses, and malignancy.

The most common cutaneous reaction with EGFR inhibitors (eg, gefitinib, cetuximab, erlotinib, and panitumumab) is a widespread papulopustular acneiform eruption.

Small-molecule TKIs include imatinib, dasatinib, nilotinib, ponatinib, bosutinib, sorafenib, sunitinib, pazopanib, axitinib, vandetanib, dovitinib, vemurafenib, dabrafenib, and ruxolitinib.

Commonly used monoclonal antibodies include rituximab, anakinra, tocilizumab, ipilimumab, nivolumab, pembrolizumab, and avelumab.

Dr. Fernandez has disclosed financial relationships (consulting, membership on advisory committee or review panels, research, independent contracting, or teaching and speaking) with commercial interests (Abbview Pharmaceuticals, Corbus Pharmaceuticals, Mallinckrodt, Novartis, Pfizer, and UCB).

doi:10.3949/ccjm.87a.19119

IOLOGIC THERAPY encompasses an expo-B nentially expanding arena of medicine. As the name implies, biologic therapies are derived from living organisms and consist largely of proteins, sugars, and nucleic acids. A classic example of an early biologic medication is insulin. These therapies have revolutionized medicine and offer targeted therapy for an increasing number of diseases, particularly in rheumatology, gastroenterology, hematologyoncology, and dermatology.

But along with these advances and the ensuing expanded use of biologic and targeted therapies have come many unique adverse effects, and some of the most commonly reported adverse effects with these new therapies are cutaneous. Cutaneous adverse effects can potentially limit the use of these agents and add cost to already expensive treatment regimens.<sup>1</sup>

It is important for physicians and other healthcare providers to be aware of these effects, have a basic understanding of how to manage patients with these reactions, and to know when to refer to a dermatologist.

This article reviews recent literature on cutaneous adverse reactions experienced with commonly prescribed biologic and targeted therapies, specifically tumor necrosis factor (TNF) alpha inhibitors, epidermal growth factor receptor (EGFR) inhibitors, small-molecule tyrosine kinase inhibitors (TKIs), and frequently used cell surface-targeted monoclonal antibodies.

### TNF ALPHA INHIBITORS

TNF alpha is a proinflammatory cytokine that plays an important role in regulation of immune cells. Dysregulation of TNF alpha is involved in the pathogenesis of numer-

TABLE 1	
Cutaneous adverse effects of tumor necrosis factor alpha antagonists	;

Examples	Cutaneous side effects	Management strategies
Adalimumab Certolizumab Etanercept Golimumab Infliximab	Infusion reactions and injection site reactions	Preinfusion treatment with oral antihistamines, acetaminophen, and intravenous steroids
	Cutaneous infections (bacterial, viral)	Frequent skin examinations, low threshold to perform cultures and initiate bacterial or fungal-targeted topical or oral therapy
		Consider varicella zoster vaccination before starting therapy
	Psoriasis	Topical therapy, methotrexate, cyclosporine, phototherapy
	Eczematous dermatitis	Gentle skin care, liberal emollients, topical steroids
	Lichenoid reactions	Discontinuation or reduction of therapy dose, topical steroids
	Cutaneous leukocytoclastic vasculitis	Discontinuation of therapy, initiation of systemic prednisone, switch to other immunosuppressive medication
	Nonmelanoma and melanoma skin cancer	Routine skin cancer surveillance, broad-spectrum sunscreen, sun avoidance, skin self-examination

ous inflammatory conditions, most notably rheumatoid arthritis, inflammatory bowel disease, psoriasis vulgaris, and psoriatic arthritis. Therefore, TNF alpha inhibitors have been successfully used to treat numerous autoimmune and inflammatory conditions.

However, these medications also have been implicated in a number of cutaneous adverse events, including infusion and injection site reactions, infection, inflammatory dermatoses, and malignancy.

Five TNF alpha inhibitors are currently available: infliximab, adalimumab, etanercept, certolizumab pegol, and golimumab (Table 1).

### Infusion reactions with infliximab

Infusion reactions associated with infliximab have been reported to occur in as many as 18% of recipients.<sup>2</sup> These reactions may be acute (onset within minutes to hours) or delayed (days to weeks), with cutaneous manifestations of flushing, urticaria, pruritus, angioedema, and a serum sickness-like reaction.

In a Danish cohort of patients with inflammatory bowel disease receiving infliximab, infusion reactions were most strongly associated with younger patients and with episodic therapy.<sup>2</sup>

Treatment for these infusion reactions is largely supportive. Preventive measures include preinfusion treatment with oral antihistamines, acetaminophen, and occasionally intravenous steroids and slowing the rate of infusion. Adding concomitant immunosuppressive medications and avoiding drug-free intervals have also been recommended.

# Injection site reactions

Injection site reactions have been reported to occur in 6% to 37% of patients receiving adalimumab, 17% to 37% of patients receiving etanercept, 6% of patients receiving golimumab, and 3.1% of those receiving certolizumab pegol.<sup>3,4</sup>

Patients can experience itching, pain, redness, irritation, bruising, or swelling at the in-

Biologic therapies have revolutionized medicine, but come with many unique adverse effects jection site. This can be seen during the first month of treatment and can last 3 to 5 days. Absence of warmth or drainage and improvement within a few days can distinguish injection site reactions from infection.

Management of these reactions is again primarily supportive. Preventive therapies similar to those described for infusion reactions, as well as cooling pads or ice packs for symptomatic relief, may be helpful. Varying the site of injection is another useful strategy. Most of these reactions are considered moderate, and rarely do patients need to discontinue the TNF alpha inhibitor because of them.

### **Cutaneous infections**

TNF alpha plays an important role in numerous complex immune signaling pathways, including cell proliferation, differentiation, apoptosis, macrophage activation, and morphogenesis of lymphoid tissue. Not surprisingly, inhibition of this cytokine leads to increased risk of cutaneous infection. Risk factors for increased cutaneous infections during TNF alpha inhibitor therapy include additional immunosuppressive therapy, malnutrition, age, and comorbidities such as chronic lung disease, alcoholism, organic brain disease, and diabetes mellitus.

A single-center, retrospective cohort study<sup>5</sup> of 583 patients with inflammatory bowel disease treated with TNF alpha inhibitors (primarily infliximab) found cutaneous infections to be the most common dermatologic complication of therapy. The cumulative incidence of cutaneous infection was 1.1% at 1 year of therapy, 6.4% at 5 years, and 17.6% at 10 years; the median time to onset was 3 years. Bacterial infections (overwhelmingly staphylococcal) were the most common and manifested as folliculitis, erysipelas, cellulitis, and abscess formation. Cutaneous infection led to discontinuation of therapy in 2.9% of those affected. Fungal cutaneous infections, particularly with Candida species, are more common when a corticosteroid is combined with a TNF alpha inhibitor, but the exact incidence is not known.

Another large cohort study of patients treated with TNF alpha inhibitors<sup>6</sup> also found an increased incidence of bacterial skin infections, as well as a high incidence of herpes-

virus skin infections. This population-based study from Spain<sup>6</sup> found cutaneous bacterial infections occurred at an incidence of 10.4 per 1,000 patient-years, and zoster infections at an incidence of 7.2 per 1,000 patient-years. Zoster infections were found more often in those receiving infliximab and adalimumab. In addition, immunosuppressive therapy in conjunction with a TNF alpha inhibitor increased the risk of zoster dissemination and complications, including bacterial superinfection and postherpetic neuralgia.

Cutaneous infections during anti-TNF alpha therapy are rarely serious, and management should include frequent skin examinations and initiation of appropriate antibacterial or antifungal topical or oral therapy. For example, acyclovir, valacyclovir, and famciclovir can be used for acute varicella zoster virus infection.

Given the current guidelines and the incidence of herpes zoster in patients receiving TNF alpha inhibitors, clinicians should strongly consider vaccination before starting therapy.<sup>6</sup> Safe use and efficacy of the recombinant vaccine in these individuals are not entirely clear. There are currently no contraindications to the recombinant vaccine in patients on moderate- to high-dose immunosuppressive therapy. However, data on efficacy and safety are not yet sufficient to recommend routinely giving the recombinant vaccine to patients actively treated with TNF alpha inhibitors.<sup>7</sup>

Human papillomavirus infections can cause anogenital warts and cervical dysplasia and may have an increased incidence in patients on TNF alpha inhibitors. A study of women with inflammatory bowel disease found that those receiving a TNF alpha inhibitor were more likely to have abnormal Papanicolaou smears than were controls (odds ratio [OR] 4.5) and those with inflammatory bowel disease not on TNF alpha inhibitors (OR 1.9).8

However, another study of 222 patients on TNF alpha inhibitors found that even after a mean of 31.4 months on the medication, there was no increase in detectable anogenital human papillomavirus infection or disease. Given the mixed findings, standard vaccination and screening schedules should be adhered to in this population.

Dysregulation of TNF alpha is involved in the pathogenesis of numerous inflammatory conditions

## **Dermatitis**

Numerous inflammatory and autoimmunelike cutaneous reactions have been reported during anti-TNF alpha therapy; they include psoriasis, eczema, lupus erythematosus, vasculitis, and others.

The terms *psoriasiform dermatitis* and *psoriasis* are sometimes used interchangeably when describing psoriasis-like lesions in the setting of anti-TNF alpha agents. We have therefore kept the terminology consistent with that used by the authors of the study being discussed.

Psoriasiform lesions. A case-control study involving 521 patients with inflammatory bowel disease treated with TNF alpha inhibitors examined those within the cohort who developed psoriasiform skin lesions. Psoriasiform lesions were reported in 3.5% of patients and most commonly involved the palms, soles, and scalp (Figure 1). Other areas that can be affected are the intertriginous and genital skin (Figure 2).

On biopsy, psoriasiform lesions have histologic features similar to those of psoriasis, and further, can resemble allergic contact dermatitis, seborrheic dermatitis, atopic dermatitis, pityriasis rubra, and lichen simplex chronicus.

One study<sup>5</sup> found a cumulative incidence of psoriasiform dermatitis of 1.1% at 1 year, 6.75% at 5 years, and 28.9% at 10 years in a cohort of patients with inflammatory bowel disease treated with TNF alpha inhibitors. In those who developed psoriasiform dermatitis, topical therapy was required in 78% and systemic therapy (methotrexate or phototherapy) in 15.2%. Remission occurred in 20.3%, and 18.6% of patients needed to discontinue TNF alpha inhibitor therapy.

Another study<sup>10</sup> examined 102 patients with TNF alpha inhibitor-induced psoriasis and found the most common forms to be plaque-type (49.5%) and scalp (47.5%). Palmoplantar pustulosis (whose differential diagnosis can include dyshidrotic eczema, contact dermatitis, pityriasis rubra pilaris, acquired palmoplantar keratoderma, tinea pedis, and tinea manuum) was also found in 41% of these patients. Topical medications alone improved the eruption in 63.5% of patients, with cyclosporine and methotrexate often successful when topical treatments alone failed.<sup>10</sup> Discontinuation of

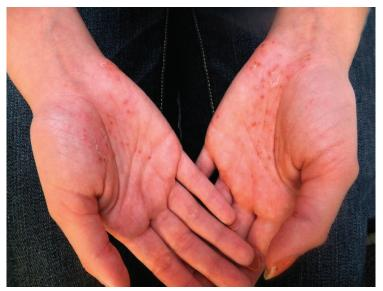

**Figure 1.** Palmar psoriasis eruption in a patient receiving infliximab treatment for Crohn disease.

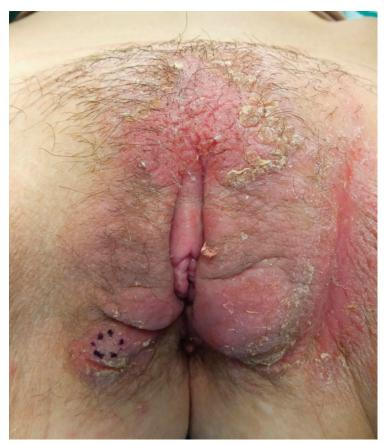

**Figure 2.** Inverse psoriasis induced by infliximab treatment for Crohn disease.

the TNF alpha inhibitor was required in 10.6% of those who developed lesions.

Notably, however, lesions commonly recur if a TNF alpha inhibitor, either the same drug or a different one, is restarted after discontinuation. In a study of patients with inflammatory bowel disease treated with TNF alpha inhibitors, 9 patients had to stop the medication because of psoriasiform lesions. Three of those were retreated with a second TNF alpha inhibitor, and all had recurrence of the lesions. Current experience has found that there is high risk of recurrence with use of the same TNF alpha agent, and about a 50% recurrence rate if using another drug in the same class. 9,10

An algorithm for treating TNF alpha inhibitor psoriasiform eruptions has been proposed and is based on severity of skin eruption and control of the underlying disease<sup>11</sup>:

- If the skin eruption is mild and the underlying disease is controlled, continue the TNF alpha inhibitor and treat the eruption topically
- If the skin eruption is mild but the underlying disease is not controlled, switching within the same class is reasonable
- If the skin eruption is moderate to severe and the underlying disease is controlled, switching within the same class is reasonable
- If the skin eruption is moderate to severe and the disease is not well controlled, discontinuing TNF alpha inhibitors altogether is warranted.

Other forms of dermatoses reported in association with TNF alpha inhibitors tend to occur less often than psoriasiform eruptions and include eczema, leukocytoclastic vasculitis, lupus erythematosus, and granulomatous dermatitis. Eczematous dermatitis, for example, has an incidence ranging from 2.2% to 23.5% in patients undergoing anti-TNF alpha therapy. Depending on severity, gentle skin care, liberal emollients, topical steroids, biopsy, or referral to dermatology is recommended.

Autoimmunity. Patients on TNF alpha inhibitors can develop autoimmune conditions that include alopecia (both autoimmune and scarring), dermatomyositis, sarcoidosis, and antiphospholipid syndrome. Specifically, leukocytoclastic vasculitis and TNF alpha inhibitor-induced lupuslike syndrome (TAILS) will be discussed below.

Leukocytoclastic vasculitis associated with TNF alpha inhibitors typically manifests as a cutaneous small-vessel vasculitis. Discontinuation of therapy is required in 94% to 100% of patients with TNF alpha inhibitor-induced leukocytoclastic vasculitis, and initiation of systemic prednisone or other immunosuppressive medication or both is sometimes required or recommended.<sup>13</sup>

TAILS, a form of drug-induced lupus, is rare (incidence ≤ 1%), most commonly affects middle-aged women, and presents weeks to years after starting the TNF alpha inhibitor, particularly infliximab and etanercept. <sup>13</sup> A maculopapular rash, malar rash, photosensitivity, and alopecia are common skin manifestations, seen in 72% of patients. Noncutaneous manifestations include arthritis, serositis, myositis, anemia, leukopenia, renal, and neurologic disorders.

If TAILS is suspected, patients can be screened for laboratory findings seen in lupus. Positive results for antibodies occur as follows: antinuclear antibody 91%, anti-dsDNA 64%, and antiphospholipid antibody 11% to 50%. Antihistone is also frequently found. In a study of 53 patients with rheumatoid arthritis receiving infliximab, the prevalence of antinuclear antibody at a dilution greater than 1:100 increased from 24% at baseline to 77% at 30 weeks and 69% at 54 weeks. Other studies in patients with rheumatoid arthritis have shown induction of antinuclear antibody and anti-dsDNA after the use of infliximab and etanercept.

Of note, in some conditions such as rheumatoid arthritis, patients may already have underlying lupus features. However, TNF alpha inhibitors may trigger additional lupus features, leading to a diagnosis of TAILS. Withdrawal of the TNF alpha inhibitor and referral to dermatology or rheumatology are recommended in these cases.

Treatment for TAILS generally includes topical steroids, antimalarials, and possibly switching to another TNF alpha inhibitor.

# Malignancy risk

Findings are mixed on whether TNF alpha inhibitors increase the risk of nonmelanoma skin cancer.<sup>14</sup> In a meta-analysis of 4 observational studies with 28,000 patients, the risk of non-

Evidence
is mixed
on whether
TNF alpha
inhibitors
increase
the risk
of skin cancer,
but caution
is reasonable

TABLE 2  Cutaneous adverse effects of epidermal growth factor receptor inhibitors				
Examples	<b>Cutaneous side effects</b>	Management strategies		
Cetuximab Erlotinib Gefitinib Panitumumab	Papulopustular acneiform eruption	Prevention with minocycline or doxycycline		
		Topical and systemic corticosteroids, antibiotics, oral isotretinoin		
		Oral histamine 1 (H1) antihistamines and gamma aminobutyric acid agonists for pruritus		
	Paronychial inflammation	Topical antibiotics, topical corticosteroids, electrodes- sication for larger lesions, rarely photodynamic therapy		
	Stevens-Johnson syndrome— toxic epidermal necrolysis	Discontinue therapy		

melanoma skin cancer was significantly higher among patients exposed to these drugs.<sup>14</sup> However, the data are confounded by past or concomitant use of phototherapy or other immunosuppressive agents.

There is some evidence to suggest that patients receiving methotrexate, commonly used in rheumatoid arthritis, are at increased risk of nonmelanoma skin cancer, possibly due to the photosensitizing nature of methotrexate. <sup>15</sup> One study in particular <sup>15</sup> examined the rate of development of a second nonmelanoma skin cancer in 9,460 patients with rheumatoid arthritis or inflammatory bowel disease. It found that anti-TNF use may increase the nonmelanoma skin cancer risk when used in combination with methotrexate. However, further study is needed to eliminate confounding factors.

The link between melanoma and TNF alpha inhibitors is also not straightforward. In a Swedish cohort study, <sup>16</sup> there was a higher risk of a first invasive melanoma in patients with rheumatoid arthritis receiving TNF alpha inhibitors than in those not treated with them. Another study, <sup>16</sup> however, examined 130,315 patients who had rheumatoid arthritis and found 287 first-time melanomas. The risk was slightly higher than in the general population in the entire cohort and in those on TNF alpha inhibitors, but the differences were not statistically significant, and the overall abso-

lute incidence was quite low.

Given the mixed findings, it is therefore reasonable that all patients treated with a TNF alpha inhibitor undergo skin cancer surveillance for both melanoma and nonmelanoma skin cancer, use broad-spectrum sunscreens, and practice sun avoidance and skin self-examination. If malignant melanoma is found, it is reasonable to stop the TNF inhibitor.

# ■ EPIDERMAL GROWTH FACTOR RECEPTOR INHIBITORS

EGFR is a transmembrane glycoprotein that, when activated, leads to the autophosphory-lation of tyrosine kinase receptor, initiating a cascade of downstream signaling pathways involved in regulating cellular proliferation, differentiation, and survival. EGFR inhibitors block this pathway in tumor cells and are predominantly used in non-small cell lung cancer, colorectal cancer, pancreatic cancer, and head and neck cancer. Examples include gefitinib, cetuximab, erlotinib, and panitumumab (Table 2).

### **Acneiform reactions**

The most common cutaneous reaction with EGFR inhibitors is a widespread papulopustular acneiform eruption consisting of erythematous follicle-based papules and pustules without comedones.

The most common skin reaction to EGFR inhibitors is a widespread papulopustular, acneiform eruption

Keratoacanthoma, squamous

TABLE 3				
Cutaneous adverse effects of small-molecule tyrosine kinase inhibitors				
Examples	Adverse effects	Management strategies		
Axitinib Bosutinib Dabrafenib	Rash (exanthematous papular eruption)	Discontinue and then reintroduce at lower dose, temporary course of oral corticosteroid		
Dasatinib Dovitinib	Hand-foot skin reactions	Topical emollients, topical urea, salicylic acid, topical corticosteroid		
Imatinib				

More than half of patients taking these drugs experience an acneiform eruption. It is usually mild or moderate but can be severe in a minority of cases. The acneiform eruption is often dose-dependent and begins within 1 week of treatment.<sup>17</sup>

cell carcinoma

Acneiform eruption

The lesions commonly present on the face and trunk, spare the palms and soles, and are associated with pruritus.

While management depends on the severity, consultation with a dermatologist is recommended for most patients, particularly if the reaction lasts more than 2 weeks or is severe. Prevention can include medications such as minocycline or doxycycline. Treatment can include topical and systemic corticosteroids, antibiotics, and oral isotretinoin. If there is pruritus, oral histamine 1 (H1) antihistamines can be used. Gamma aminobutyric acid agonists such as gabapentin and pregabalin can be used as second-line treatments for itching.

Toenail inflammation

Nilotinib

**Pazopanib** 

Ponatinib Ruxolitinib

Sorafenib

Sunitinib

Vandetanib Vemurafenib

A study of 10 patients suggested paronychial inflammation, commonly with pyogenic granuloma-like lesions, as another cutaneous manifestation. Paronychia in the great toe often occurs first, and secondary bacterial infection (commonly *Staphylococcus aureus*) can occur as well.

Treatment with topical antibiotics, topical corticosteroids, electrodessication for larger

lesions, and, more rarely, photodynamic therapy, can be effective.

Phototherapy, intralesional methotrexate, retinoids

Topical antiseptics and antibiotics, oral antibiotics,

systemic isotretinoin, short course of a low-dose

### Other reactions

systemic corticosteroid

and excision

EGFR inhibitors have also been associated with hair changes including development of brittle, fine, and curly hair on the scalp and extremities.

Xerosis with desquamation, small aphthous ulcerations of the oral and nasal mucosa, photosensitivity, and urticaria have also been noted.

Cases of Stevens-Johnson syndrome–toxic epidermal necrolysis have been associated with erlotinib therapy, but the incidence is low.<sup>19</sup> Discontinuation is recommended if any sign of a bullous or exfoliative eruption occurs.

## SMALL-MOLECULE TYROSINE KINASE INHIBITORS

TKIs block intracellular signaling pathways that regulate cellular functions such as proliferation and differentiation in tumor cells. Different small molecules may target different components of the tyrosine kinase signaling cascade. Examples include imatinib, dasatinib, nilotinib, ponatinib, bosutinib, sorafenib, sunitinib, pazopanib, axitinib, vandetanib, dovitinib, vemurafenib, dabrafenib, and ruxolitinib (Table 3).

Smallmolecule
tyrosine
kinase
inhibitors
block
intracellular
signaling
pathways
in tumor cells

### **Imatinib**

Imatinib is commonly used to treat Philadelphia-chromosome–positive chronic myelogenous leukemia (Ph+CML) and gastro-intestinal stromal tumors. It can trigger skin eruptions, sometimes in up to 1 in 5 (20%) treated patients. A study of 532 patients with chronic-phase CML treated with imatinib daily found that 32% reported a rash or related cutaneous event.<sup>20</sup> Most commonly, the rash presented as an exanthematous papular eruption.

When mild, this rash will resolve spontaneously. However, more severe skin eruptions may require stopping treatment for 2 weeks, and then restarting at a lower dose. Upon reintroduction, a potential strategy is to temporarily add an oral corticosteroid to minimize risk of a repeat cutaneous reaction.

Beyond rash, one prospective study of 54 patients on imatinib found that 7% developed photosensitivity and 7% developed a psoriasiform eruption.<sup>21</sup> Imatinib has also been linked to Stevens-Johnson syndrome, acute generalized exanthematous pustulosis, and Sweet syndrome (acute febrile neutrophilic dermatosis). Discontinuation is recommended in these cases. For the latter two, the decision to attempt retreatment depends on the extent of the reaction and if there are therapeutic alternatives.

### **Second-generation TKIs**

Dasatinib, nilotinib, ponatinib, and bosutinib are second-generation TKIs that are used for treatment of Ph+CML. There are a number of cutaneous findings to be aware of when encountering these drugs.

Phase 1 and 2 studies of dasatinib found that of 911 patients, 35% had cutaneous eruptions, including localized and generalized erythema, papular eruptions, and pruritus.<sup>22</sup>

In phase 1 and 2 studies of nilotinib, 20% to 28% suffered a nonspecific rash, 15% to 24% had pruritus, and 12% had dry skin.<sup>23</sup>

Bosutinib can cause adverse dermatologic concerns in 20% to 44% of patients, including erythema, maculopapular eruption, pruritic rash, allergic dermatitis, acne, folliculitis, and skin exfoliation.<sup>24</sup>

Treatments for the above reactions generally include topical and systemic cortico-

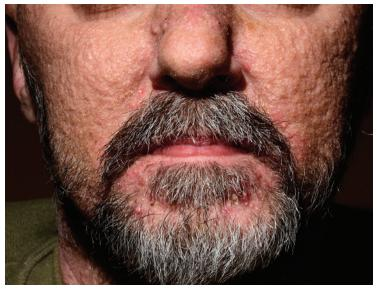

**Figure 3.** Acneiform eruption in a patient receiving dovitinib for glioblastoma.

steroids, isotretinoin, and oral H1 antihistamines, depending on the specific concern.

Sorafenib and sunitinib are multitargeted TKIs whose most common cutaneous effects involve hand-foot skin reactions. A metaanalysis involving 6,011 patients on sorafenib found hand-foot skin reactions occurred in 39%, while less common cutaneous reactions included all-grade rash or desquamation (35.4%), alopecia (25.5%), pruritus (14%), and dry skin (14.1%).25 Patients treated with sunitinib or sorafenib who develop handfoot skin reactions tend to develop localized tender lesions in friction areas that can become blistered or hyperkeratotic. Handfoot skin reactions appear more commonly with sorafenib than with sunitinib, and their severity with higher doses is a pattern found specifically in sorafenib recipients.<sup>26</sup> For mild hand-foot skin reactions, dosing of the medication can remain the same, and topical emollients, topical urea, or salicylic acid may be effective. In more severe cases, treatment may require a topical corticosteroid or temporary reduction in dose.

Sorafenib has also been associated with cutaneous squamoproliferative lesions such as keratoacanthomas and squamous cell carcinomas.<sup>27</sup> Of note, lesions have the potential to regress upon cessation of therapy. Complete surgical excision, similar to treatment of those not

Knowing when to reduce the dose, stop the drug, give steroids or antibiotics, or refer to a dermatologist will be highly useful

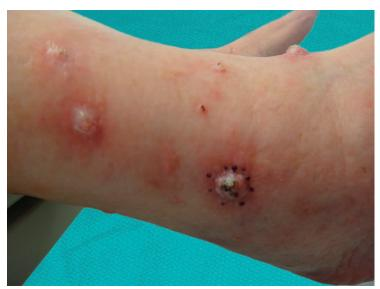

**Figure 4.** Eruptive squamous cell carcinoma keratoacanthomas in a patient receiving ruxolitinib for primary myelofibrosis.

on the drug, can be employed in these cases.

Pazopanib, axitinib, vandetanib, and dovitinib are all multitargeted TKIs. Pazopanib is used for advanced renal cell carcinoma and soft-tissue sarcoma. When studied in 290 patients with renal cell carcinoma, changes in hair color occurred in 38% of recipients.<sup>28</sup>

Axitinib is approved for the treatment of advanced renal cell carcinoma. Of 984 patients, 29.2% had hand-foot skin reactions.<sup>29</sup> Vandetanib is used for patients with medullary thyroid cancer and lung cancer. It can present with skin reactions of dermatitis, acneiform eruption, dry skin, pruritus, photosensitivity, or hand-foot skin reactions in 28% to 71% of patients.<sup>30</sup>

Dovitinib is used in renal cell carcinoma and melanoma. It has been reported to cause acneiform eruptions and eruptive facial milia and comedones (**Figure 3**).<sup>31</sup> Topical antiseptics, topical antibiotics, oral antibiotics, and systemic isotretinoin can be used for treatment. A short course of a low-dose systemic corticosteroid can also be useful to control inflammation.<sup>31</sup>

Vemurafenib and dabrafenib are inhibitors of the kinase domain in mutant BRAF (a serine-threonine kinase) and are used for treatment of metastatic melanoma with a V600E BRAF mutation. In clinical trials in 675 pa-

tients, vemurafenib was associated with a rash in 18% of patients, photosensitivity in 12%, squamous cell carcinoma or keratoacanthoma in 18% to 26%, and alopecia in 8%.<sup>32</sup> Dabrafenib also has been associated with development of keratoacanthomas or well-differentiated cutaneous squamous cell carcinoma in 6% to 26% of patients.<sup>33</sup> Treatment of these skin lesions can include phototherapy, intralesional methotrexate, retinoids, or surgical excision.

Ruxolitinib is a Janus-associated kinase inhibitor used in the treatment of myelofibrosis and polycythemia vera. Ruxolitinib is particularly associated with the development of skin cancer, as 17.1% of patients on the therapy developed basal cell carcinoma or squamous cell carcinoma compared with 2.7% of patients on alternate available therapy for myelofibrosis (**Figure 4**).<sup>34</sup> A case series reported 5 patients with a history of myelofibrosis treated with ruxolitinib who developed multiple skin cancers with aggressive features, including a lentigo maligna melanoma.<sup>34</sup>

# CELL SURFACE-TARGETED MONOCLONAL ANTIBODIES

Monoclonal antibodies are drugs directed against specific antigens on cells that cause disease. These drugs may assist in immune modulation, cell killing, or blocking a physiologic ligand-receptor interaction. Not surprisingly, monoclonal antibodies are used in the treatment of immunologic diseases and cancer therapy. Although the number of monoclonal antibodies designed as drugs has been increasing substantially since 1985, common ones include rituximab, anakinra, tocilizumab, ipilimumab, nivolumab, pembrolizumab, avelumab, and tofacitinib (Table 4).

# Rituximab, an anti-CD20 monoclonal antibody

Rituximab is a chimeric murine-human monoclonal antibody against CD20 used in rheumatoid arthritis, autoimmune disorders, and lymphoproliferative disorders. While dermatologically it is relatively benign, it has been reported to cause infusion reactions. Standard practice is to premedicate with acetaminophen and diphenhydramine 30 minutes before the first and second infusions.

Rituximab, relatively benign dermatologically, has been reported to cause infusion reactions

TABLE 4  Cutaneous adverse effects of cell surface-targeted monoclonal antibodies				
Examples	Adverse effects	Management strategies		
Anakinra Avelumab Ipilimumab Nivolumab Pembrolizumab Rituximab Tocilizumab Tofacitinib	Infusion reactions	Premedicate with acetaminophen and diphen- hydramine 30 minutes before the first and second infusions		
	Serum sickness	Pulse methylprednisolone therapy		
	Stevens-Johnson syndrome/ toxic endothelial necrolysis and vesiculobullous dermatitis	Discontinue therapy		
	Rash (lichenoid, bullous, pso- riasiform, macular, morbiliform morphologies)	Topical corticosteroids, systemic steroids		

Serum sickness has also been reported with rituximab, and is seen visibly as a morbilliform skin eruption with acral accentuation.<sup>35</sup> Treatment for this reaction includes pulse methylprednisolone therapy, which can be effective in resolving symptoms over 48 hours.

Less commonly, Stevens-Johnson syndrome—toxic epidermal necrolysis and vesiculobullous dermatitis can occur with rituximab, in which case discontinuation is recommended.

### Other monoclonal antibodies

Other commonly used monoclonal antibodies include anakinra, tocilizumab, and ipilimumab.

Anakinra is a recombinant human interleukin 1 receptor antagonist used to treat rheumatoid arthritis, systemic juvenile idiopathic arthritis, adult-onset Still disease, and, in select patients, recurrent pericarditis. Case reports note new-onset psoriasis with this drug, as well as injection-site reactions.<sup>36</sup>

**Tocilizumab** is an anti-human interleukin 6 receptor antibody used for rheumatoid arthritis and giant cell arteritis. It rarely presents with skin rash, but is most notable for hypersensitivity reactions upon infusion.<sup>37</sup>

**Ipilimumab** is a monoclonal antibody directed against cytotoxic T-lymphocyte antigen 4 used to treat patients with advanced melanoma.

In 41 patients treated with ipilimumab,

34.1% developed cutaneous adverse events that included rash (7.3%), folliculitis (7.3%), mucositis (2.4%), rosacea (2.4%), eczema (2.4%), acneiform eruption (2.4%), syringometaplasia mucinosa (2.4%;), Stevens-Johnson syndrome (2.4%), and vitiligo (4.9%). Approximately 5% of the patients complained of severe xerosis and 10% of pruritus.<sup>38</sup>

Treatment for these cutaneous manifestations is similar to that described in previous sections.

Nivolumab, pembrolizumab, and avelumab bind to programmed cell death ligand-1 (PD-L1), enhancing the host immune response by preventing tumor cells from suppressing endogenous T-cell activity. Cutaneous eruptions described with these medications include lichenoid, bullous, psoriasiform, macular, and morbilliform morphologies. Cases of Stevens-Johnson syndrome—toxic epidermal necrolysis have also been reported (Figure 5).

Treatment with topical corticosteroids, systemic steroids, or discontinuation of the anti-PD-L1 inhibitor may be effective depending on the severity of the eruption.<sup>39</sup>

### BE ON THE LOOKOUT

Biologic medications are becoming critical in medicine, for treating conditions ranging from autoimmune diseases to metastatic cancers. They are reducing mortality and substantially

Biologic medications are becoming critical in medicine for conditions ranging from autoimmune disease to metastatic cancer

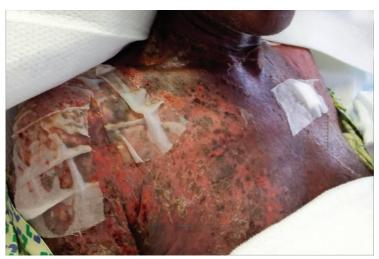

**Figure 5.** Toxic epidermal necrolysis in a patient receiving pembrolizumab for Sézary syndrome.

### REFERENCES

- Treudler R. New drug therapies and their effect on the skin. J Dtsch Dermatol Ges 2009; 7(7):623–637. doi:10.1111/j.1610-0387.2009.07139.x
- Steenholdt C, Svenson M, Bendtzen K, Thomsen O, Brynskov J, Ainsworth M. Severe infusion reactions to infliximab: aetiology, immunogenicity and risk factors in patients with inflammatory bowel disease. Aliment Pharmacol Ther 2011; 34(1):51–58. doi:10.1111/j.1365-2036.2011.04682.x
- AbbVie, Inc. HUMIRA (adalimumab) injection, for subcutaneous use. Highlights of prescribing information. www.accessdata.fda.gov/drug-satfda\_docs/label/2017/125057s399lbl.pdf. Accessed April 7, 2020.
- Capogrosso Sansone A, Mantarro S, Tuccori M, et al. Safety profile
  of certolizumab pegol in patients with immune-mediated inflammatory diseases: a systematic review and meta-analysis. Drug Saf 2015;
  38(10):869–888. doi:10.1007/s40264-015-0336-2
- Fréling E, Baumann C, Cuny JF, et al. Cumulative incidence of, risk factors for, and outcome of dermatological complications of anti-TNF therapy in inflammatory bowel disease: a 14-year experience. Am J Gastroenterol 2015; 110(8):1186–1196. doi:10.1038/ajg.2015.205
- Hernández MV, Sanmartí R, Cañete JD, et al; BIOBADASER 2.0 Study Group. Cutaneous adverse events during treatment of chronic inflammatory rheumatic conditions with tumor necrosis factor antagonists: study using the Spanish registry of adverse events of biological therapies in rheumatic diseases. Arthritis Care Res (Hoboken) 2013; 65(12):2024–2031. doi:10.1002/acr.22096
- Mocci G, Marzo M, Papa A, Armuzzi A, Guidi L. Dermatological adverse reactions during anti-TNF treatments: focus on inflammatory bowel disease. J Crohns Colitis 2013; 7(10):769–779. doi:10.1016/j.crohns.2013.01.009
- Kane S, Khatibi B, Reddy D. Higher incidence of abnormal Pap smears in women with inflammatory bowel disease. Am J Gastroenterol 2008; 103(3):631–636. doi:10.1111/j.1572-0241.2007.01582.x
- George LA, Gadani A, Cross RK, Jambaulikar G, Ghazi LJ. Psoriasiform skin lesions are caused by anti-TNF agents used for the treatment of inflammatory bowel disease. Dig Dis Sci 2015; 60(11):3424–3430. doi:10.1007/s10620-015-3763-0
- Mazloom SE, Yan D, Hu JZ, et al. TNF-a inhibitor-induced psoriasis: a decade of experience at the Cleveland Clinic. J Am Acad Dermatol 2018. doi:10.1016/j.jaad.2018.12.018. Epub ahead of print.
- Li SJ, Perez-Chada LM, Merola JF. TNF inhibitor-induced psoriasis: proposed algorithm for treatment and management. J Psoriasis Psoriatic Arthritis 2019; 4(2):70–80. doi:10.1177/2475530318810851
- 12. Cleynen I, Van Moerkercke W, Billiet T, et al. Characteristics of skin

improving quality of life.

It is therefore important that physicians be armed with knowledge about the cutaneous adverse events of these medications and basic treatment steps. For example, knowing when to reduce the dose or discontinue the drug, supplement with topical or oral steroids or antibiotics, or refer to a dermatologist will be highly useful when caring for patients on these biologics. These innovative medications will only reach their maximum effectiveness when we as providers understand and manage adverse events appropriately.

**Acknowledgment**: The authors would like to thank Mrs. Janine Sot, MBA, for her expertise in creating the figures in this manuscript.

- lesions associated with anti-tumor necrosis factor therapy in patients with inflammatory bowel disease: a cohort study. Ann Intern Med 2016; 164(1):10–22. doi:10.7326/M15-0729
- Ramos-Casals M, Brito-Zerón P, Soto MJ, Cuadrado MJ, Khamashta MA. Autoimmune diseases induced by TNF-targeted therapies. Best Pract Res Clin Rheumatol 2008; 22(5):847–861. doi:10.1016/j.berh.2008.09.008
- Mariette X, Matucci-Cerinic M, Pavelka K, et al. Malignancies associated with tumour necrosis factor inhibitors in registries and prospective observational studies: a systematic review and meta-analysis.
   Ann Rheum Dis 2011; 70(11):1895–1904. doi:10.1136/ard.2010.149419
- Scott FI, Mamtani R, Brensinger CM, et al. Risk of nonmelanoma skin cancer associated with the use of immunosuppressant and biologic agents in patients with a history of autoimmune disease and nonmelanoma skin cancer. JAMA Dermatol 2016; 152(2):164–172. doi:10.1001/jamadermatol.2015.3029
- Mercer LK, Askling J, Raaschou P, et al. Risk of invasive melanoma in patients with rheumatoid arthritis treated with biologics: results from a collaborative project of 11 European biologic registers. Ann Rheum Dis 2017; 76(2):386–391. doi:10.1136/annrheumdis-2016-209285
- Fabbrocini G, Panariello L, Caro G, Cacciapuoti S. Acneiform rash induced by EGFR inhibitors: review of the literature and new insights.
   Skin Appendage Disord 2015; 1(1):31–37. doi:10.1159/000371821
- Busam KJ, Capodieci P, Motzer R, Kiehn T, Phelan D, Halpern AC. Cutaneous side-effects in cancer patients treated with the antiepidermal growth factor receptor antibody C225. Br J Dermatol 2001; 144(6):1169–1176. doi:10.1046/j.1365-2133.2001.04226.x
- Jatoi A, Nguyen PL. Do patients die from rashes from epidermal growth factor receptor inhibitors? A systematic review to help counsel patients about holding therapy. Oncologist 2008; 13(11):1201– 1204. doi:10.1634/theoncologist.2008-0149
- Druker BJ, Talpaz M, Resta DJ, et al. Efficacy and safety of a specific inhibitor of the BCR-ABL tyrosine kinase in chronic myeloid leukemia. N Engl J Med 2001; 344(14):1031–1037. doi:10.1056/NEJM200104053441401
- Kantarjian H, Sawyers C, Hochhaus A, et al; International STI571
   CML Study Group. Hematologic and cytogenetic responses to imatinib mesylate in chronic myelogenous leukemia. N Engl J Med 2002; 346(9):645–652. doi:10.1056/NEJMoa011573
- Heidary N, Naik H, Burgin S. Chemotherapeutic agents and the skin: an update. J Am Acad Dermatol 2008; 58(4):545–570. doi:10.1016/j.jaad.2008.01.001
- 23. Kantarjian H, Giles F, Wunderle L, et al. Nilotinib in imatinib-resistant

### PASADYN AND COLLEAGUES

- CML and Philadelphia chromosome-positive ALL. N Engl J Med 2006; 354(24):2542–2551. doi:10.1056/NEJMoa055104
- Cortes JE, Kantarjian HM, Brümmendorf TH, et al. Safety and efficacy
  of bosutinib (SKI-606) in chronic phase Philadelphia chromosomepositive chronic myeloid leukemia patients with resistance or intolerance to imatinib. Blood 2011; 118(17):4567–4576.
  doi:10.1182/blood-2011-05-355594
- 25. Abdel-Rahman O, Fouad M. Risk of mucocutaneous toxicities in patients with solid tumors treated with sunitinib: a critical review and meta analysis. Expert Rev Anticancer Ther 2015; 15(1):129–141. doi:10.1586/14737140.2015.985660
- Strumberg D, Awada A, Hirte H, et al. Pooled safety analysis of BAY 43-9006 (sorafenib) monotherapy in patients with advanced solid tumours: is rash associated with treatment outcome? Eur J Cancer 2006; 42(4):548–556. doi:10.1016/j.ejca.2005.11.014
- Arnault JP, Wechsler J, Escudier B, et al. Keratoacanthomas and squamous cell carcinomas in patients receiving sorafenib. J Clin Oncol 2009; 27(23):e59–e61. doi:10.1200/JCO.2009.23.4823
- Sternberg CN, Davis ID, Mardiak J, et al. Pazopanib in locally advanced or metastatic renal cell carcinoma: results of a randomized phase III trial. J Clin Oncol 2010; 28(6):1061–1068. doi:10.1200/JCO.2009.23.9764
- Fischer A, Wu S, Ho AL, Lacouture ME. The risk of hand-foot skin reaction to axitinib, a novel VEGF inhibitor: a systematic review of literature and meta-analysis. Invest New Drugs 2013; 31(3):787–797. doi:10.1007/s10637-013-9927-x
- Wells SA Jr, Gosnell JE, Gagel RF, et al. Vandetanib for the treatment of patients with locally advanced or metastatic hereditary medullary thyroid cancer. J Clin Oncol 2010; 28(5):767–772. doi:10.1200/JCO.2009.23.6604
- Hsiao YW, Lin YC, Hui RC, Yang CH. Fulminant acneiform eruptions after administration of dovitinib in a patient with renal cell carcinoma. J Clin Oncol 2011; 29(12):e340–e341. doi:10.1200/JCO.2010.32.9458

- Chapman PB, Hauschild A, Robert C, et al; BRIM-3 Study Group. Improved survival with vemurafenib in melanoma with BRAF V600E mutation. N Engl J Med 2011; 364(26):2507–2516. doi:10.1056/NEJMoa1103782
- Ascierto PA, Minor D, Ribas A, et al. Phase II trial (BREAK-2) of the BRAF inhibitor dabrafenib (GSK2118436) in patients with metastatic melanoma. J Clin Oncol 2013; 31(26):3205–3211. doi:10.1200/ICO.2013.49.8691
- Blechman AB, Cabell CE, Weinberger CH, et al. Aggressive skin cancers occurring in patients treated with the Janus kinase inhibitor ruxolitinib. J Drugs Dermatol 2017; 16(5):508–511. pmid:28628689
- Guan M, Zhou YP, Sun JL, Chen SC. Adverse events of monoclonal antibodies used for cancer therapy. Biomed Res Int 2015; 2015:428169. doi:10.1155/2015/428169
- Vila AT, Puig L, Fernández-Figueras MT, Laiz AM, Vidal D, Alomar A. Adverse cutaneous reactions to anakinra in patients with rheumatoid arthritis: clinicopathological study of five patients. Br J Dermatol 2005; 153(2):417–423. doi:10.1111/j.1365-2133.2005.06635.x
- Rocchi V, Puxeddu I, Cataldo G, et al. Hypersensitivity reactions to tocilizumab: role of skin tests in diagnosis. Rheumatology (Oxford) 2014; 53(8):1527–1529. doi:10.1093/rheumatology/keu181
- Dika E, Ravaioli GM, Fanti PA, et al. Cutaneous adverse effects during ipilimumab treatment for metastatic melanoma: a prospective study. Eur J Dermatol 2017; 27(3):266–270. doi:10.1684/ejd.2017.3023
- Shen J, Chang J, Mendenhall M, Cherry G, Goldman JW, Kulkarni RP. Diverse cutaneous adverse eruptions caused by anti-programmed cell death-1 (PD-1) and anti-programmed cell death ligand-1 (PD-L1) immunotherapies: clinical features and management. Ther Adv Med Oncol 2018; 10:1758834017751634. doi:10.1177/1758834017751634

Address: Christine B. Warren, MD, MS, Department of Dermatology, A61, Cleveland Clinic, 9500 Euclid Avenue, Cleveland, OH 44195; warrenc@ccf.org