Firas Bahdi, MD

Department of Medicine, Baylor College of Medicine, Houston, TX

Shilpa Jain, MD

Assistant Professor, Department of Pathology and Immunology, Baylor College of Medicine, Houston, TX

Suneal Kumar Agarwal, MD, FACG

Assistant Professor, Department of Medicine, Section of Gastroenterology and Hepatology, Baylor College of Medicine, Houston, TX

Cryptosporidiosis in an immunosuppressed patient with persistent diarrhea

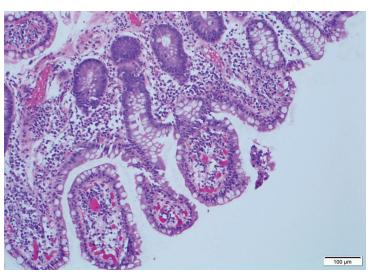

Figure 1. Hematoxylin and eosin stain of terminal ileum biopsy (scale bar 100 μ m) revealed marked increased lymphoplasmacytic infiltrate in the lamina propria, with villous blunting.

A 29-YEAR-OLD WOMAN receiving immunosuppressants for bilateral lung transplant performed 14 years earlier because of a surfactant protein C deficiency presented with a 1-month history of worsening watery diarrhea, nausea, vomiting, abdominal cramping, and subjective fevers. She said she had no hematochezia, hematemesis, suspicious food intake, recent contact with sick people, or family history of inflammatory bowel disease.

Her medications included tacrolimus, mycophenolate, and low-dose prednisone with no recent dosage adjustments. Her most recent

doi:10.3949/ccjm.88a.20016

tacrolimus level, measured 3 months earlier, was 8.8 ng/mL (reference range 10–20 ng/mL), and her average absolute lymphocyte count was 4.78×10^9 /L (reference range 1.18– 3.74×10^9 /L). The physical examination was unremarkable except for mild generalized abdominal tenderness and signs of dehydration.

■ INVESTIGATING THE CAUSE

The patient was admitted for intravenous fluid administration and diarrhea workup. The differential diagnosis included a broad array of typical and opportunistic gastrointestinal infections, especially those with a higher incidence in immunosuppressed hosts, including parasites (eg, Giardia, Cryptosporidium), bacteria (eg, Clostridioides difficile, Campylobacter), and viruses (eg, cytomegalovirus). Noninfectious causes including medication toxicity, immunologic reactions, inflammatory bowel disease, and malignancy also were considered.

Results of the complete blood cell count were normal. Her aminotransferase levels were mildly elevated, with an alanine aminotransferase of 60 U/L (reference range 6–55 U/L) and aspartate aminotransferase of 41 U/L (reference range 5–34 U/L); alkaline phosphatase and total bilirubin levels were normal. Her tacrolimus level was 16.2 ng/mL. A quantitative cytomegalovirus DNA test was negative.

Stool tests for fecal leukocytes, ova and parasites, C difficile toxin (using a polymerase chain reaction test), Shiga toxins, Giardia antigen, and pancreatic fecal elastase were normal. The fecal calprotectin level was 189 μ g/g (reference range 0–120 μ g/g).

Further workup

Abdominal computed tomography with contrast enhancement showed no acute intraabdominal abnormalities.

The patient underwent upper endoscopy and colonoscopy, with normal findings. Multiple biopsies were taken, including some of the terminal ileum. Results showed nonspecific villous blunting (Figure 1) and many mucosal apical basophilic circular-shaped organisms with epicellular invasion and marked increased lymphoplasmacytic infiltrate in the lamina propria (Figure 2). All of these are consistent with cryptosporidiosis.

Stool sample immunofluorescent assays for *Cryptosporidium* oocyst antigens later confirmed the diagnosis of cryptosporidiosis.

CRYPTOSPORIDIOSIS

Cryptosporidium parvum and Cryptosporidium hominis are unicellular parasites that usually cause self-limited diarrhea in immunocompetent hosts; however, they can cause life-threatening diarrhea in immunocompromised patients, especially those with impaired cell-mediated immunity or interferon-gamma production.¹

The pathophysiology of diarrhea remains unclear. Theories suggest a combination of malabsorption and secretory diarrhea secondary to mucosal attachment, villous architecture distortion, epicellular invasion, inflammatory response, and cellular apoptosis. ^{1–2} *Cryptosporidia* can also involve the biliary system by spreading through the intestinal lumen.

Direct immunofluorescence and polymerase chain reaction testing are the most sensitive and specific diagnostic tests for cryptosporidiosis.³ Although routine stool examination for ova and parasites remains the simplest and most widely available test, its sensitivity is limited by low levels of oocyst shedding and variable microscopic expertise.

In general, microscopy of tissue biopsies from the gastrointestinal tract is limited by the patchy distribution of infection; however, it was the key to the diagnosis in our patient.

Therapy in immunocompromised patients, other than those with human immunodefi-

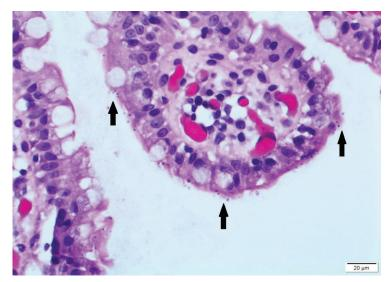

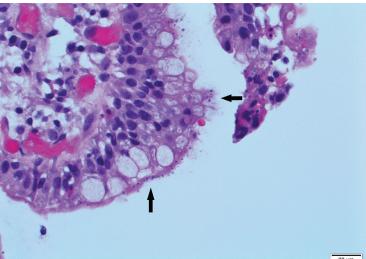

Figure 2. Hematoxylin and eosin stain of terminal ileum biopsy (scale bar 20 μ m) revealed many mucosal, apical, basophilic, circular-shaped organisms, with epicellular invasion (black arrows).

ciency virus infection, involves reducing the dose of immunosuppressive therapy and initiating dual antibiotics.⁴

We treated our patient with 14 days of nitazoxanide 500 mg twice daily and azithromycin 500 mg daily and reduced her mycophenolate dose, and her symptoms resolved.

DISCLOSURES

The authors report no relevant financial relationships which, in the context of their contributions, could be perceived as a potential conflict of interest.

CRYPTOSPORIDIOSIS

REFERENCES

- Lendner M, Daugschies A. Cryptosporidium infections: molecular advances. Parasitology 2014; 141(11):1511–1532. doi:10.1017/S0031182014000237
- Heyworth MF. Parasitic diseases in immunocompromised hosts. Cryptosporidiosis, isosporiasis, and strongyloidiasis. Gastroenterol Clin North Am 1996; 25(3):691–707. doi:10.1016/s0889-8553(05)70269-7
- 3. Adeyemo FE, Singh G, Reddy P, Stenström TA. Methods for the detection of *Cryptosporidium* and *Giardia*: from microscopy to nucleic acid
- based tools in clinical and environmental regimes. Acta Trop 2018; 184:15–28. doi:10.1016/j.actatropica.2018.01.011
- Legrand F, Grenouillet F, Larosa F, et al. Diagnosis and treatment of digestive cryptosporidiosis in allogeneic haematopoietic stem cell transplant recipients: a prospective single centre study. Bone Marrow Transplant 2011; 46(6):858–862. doi:10.1038/bmt.2010.200

Address: Suneal Kumar Agarwal, MD, FACG, Department of Medicine, Baylor College of Medicine, 7200 Cambridge Street, Suite 8B, Houston, TX 77030; suneal.agarwal@bcm.edu