

Nicholas L. Kensey, DO

Department of Internal Medicine,
Brown University/Kent Hospital,
Warwick, RI

James Higgs, MD

Department of Internal Medicine;
Division of Infectious Diseases, Kent
Hospital, Warwick, RI; Assistant
Professor of Medicine, Warren Alpert
Medical School of Brown University,
Providence, RI

‘Kissing tonsils’ and splenic infarction from infectious mononucleosis



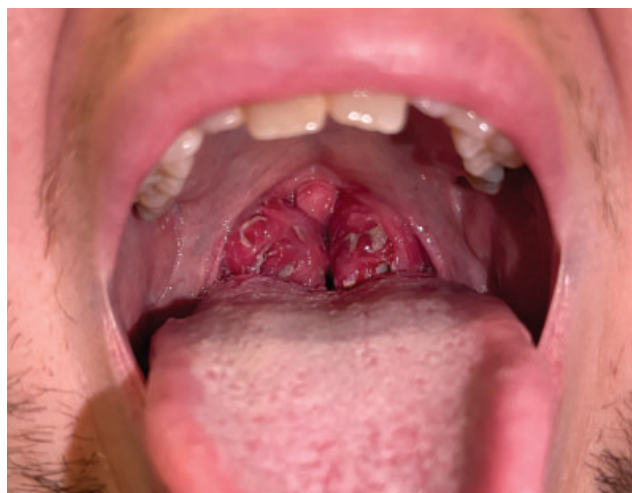

Figure 1. Image captured at bedside upon arrival to the emergency department showing “kissing tonsils.”

A 36-YEAR-OLD MAN PRESENTED to the emergency department with severe pain in the left upper quadrant. This was preceded by 10 days of nonproductive cough, sore throat, and fever. His female partner had experienced similar symptoms starting 2 days prior to his symptom onset.

Physical examination was significant for erythematous swollen tonsils with white exudates, bilateral tender cervical lymphadenopathy, and left upper quadrant tenderness. The tonsils were touching (ie, “kissing”) (Figure 1). There was no stridor or wheezing, but the patient had difficulty swallowing and tolerating oral secretions.

Laboratory studies showed a leukocytosis of $26 \times 10^9/L$ (reference range 4.0–11.0), with 56% lymphocytes and 11% atypical lymphocytes. Aminotrans-

doi:10.3949/cjcm.90a.22079



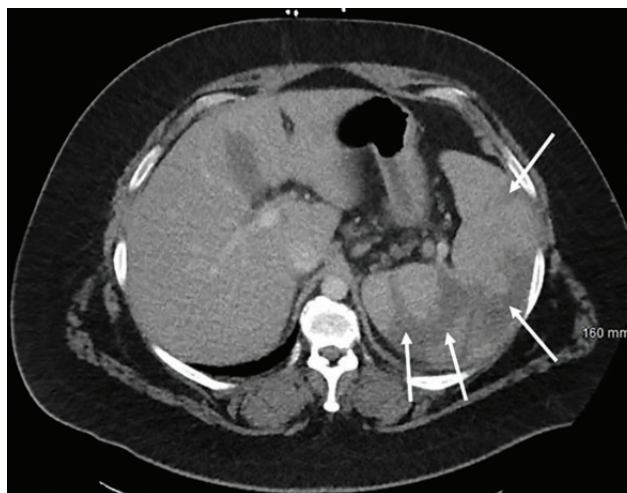

Figure 2. Axial computed tomography of the abdomen with intravenous contrast shows splenomegaly with multiple acute-appearing splenic infarcts visualized as large, wedge-shaped peripheral areas of non-enhancement (arrows).

ferases were elevated, with an aspartate aminotransferase 71 U/L (7–30), alanine aminotransferase 92 U/L (11–30), and alkaline phosphatase 119 U/L (16–100). Computed tomography (CT) of the abdomen showed splenomegaly with multiple splenic infarcts (Figure 2).

A heterophile antibody (“monospot”) test was positive, consistent with acute Epstein-Barr virus mononucleosis. Throat culture later grew beta-hemolytic group C streptococci, which was thought to represent colonization. Given the approximation of the tonsils and difficulty swallowing and tolerating secretions, steroids were initiated, and he was transferred to the intensive care unit for monitoring. He was discharged on hospital day 6 with 5 days of dexamethasone, and 8 weeks later his symptoms had resolved.

■ DIFFERENTIAL DIAGNOSIS OF TONSILLAR ENLARGEMENT

The differential diagnosis in cases of bilateral tonsillar enlargement in adults includes infection with groups A, C, and G streptococci, *Fusobacterium necrophorum*, *Neisseria gonorrhoeae*, *Corynebacterium diphtheriae*, *Toxoplasma gondii*, and viral pathogens including Epstein-Barr virus, cytomegalovirus, adenovirus, herpes simplex virus type 1, human herpesvirus type 5, measles, rubella, human immunodeficiency virus, and hepatitis A virus.^{1,2} Other causes of tonsillar enlargement include malignancy, notably squamous cell carcinoma or lymphoma, although these are less likely to present in the acute setting and are usually unilateral.³ Peritonsillar abscess should be considered, but it is also less likely to have bilateral involvement.⁴

■ ASSESSMENT OF TONSILLAR ENLARGEMENT IN INFECTIOUS MONONUCLEOSIS

The typical features of infectious mononucleosis include fever, pharyngitis, lymphadenopathy, and atypical lymphocytosis. Pharyngitis is a relatively common symptom of infectious mononucleosis and is present in an estimated 85% of cases.^{5,6} Pharyngeal inflammation is often accompanied by tonsillar exudates, which usually appear white or gray.

In rare cases, airway compromise secondary to tonsillar edema may occur, and thus it is important to focus on the patient's ability to swallow. If the patient is not tolerating oral secretions, emergent consultation with an otolaryngologist should be considered.⁵

Despite controversy regarding the use of corticosteroids in infectious mononucleosis, corticosteroids are still widely recommended in patients with evidence of significant upper airway obstruction.⁷ Addi-

tionally, intensive airway monitoring should remain a priority in cases of pharyngitis with impending airway obstruction that manifests with tonsillar enlargement, dyspnea, and difficulty tolerating secretions.

■ SPLENIC INFARCTION IN INFECTIOUS MONONUCLEOSIS

Although splenomegaly may be present in approximately 50% of patients with infectious mononucleosis, splenic infarction is a rare complication, although the exact incidence is not known.⁸ Splenic infarction may present with a wide range of clinical presentations, ranging from asymptomatic to fatal hemorrhage. Most patients present with left upper quadrant pain on presentation, though in 1 case series, 30% of patients with splenic infarction were asymptomatic.⁹

Contrast-enhanced CT remains the imaging modality of choice for diagnosis of splenic infarction. It should be noted that abdominal ultrasonography has low sensitivity for acute infarction.⁹

The pathogenesis of splenic infarction in infectious mononucleosis remains poorly understood, but it is likely multifactorial, resulting from splenic enlargement, alterations in splenic vascular circulation, and a transient prothrombotic state associated with acute infection.¹⁰ Splenic infarction is typically managed with supportive care, and patients should be monitored closely to avoid splenic rupture, a rare but serious complication that is estimated to be present in less than 0.5% of infectious mononucleosis cases.^{11,12} Patients should be advised to avoid contact sports for a minimum of 21 days to avoid this complication.¹² ■

■ DISCLOSURES

The authors report no relevant financial relationships which, in the context of their contributions, could be perceived as a potential conflict of interest.

■ REFERENCES

1. Peter J, Ray CG. Infectious mononucleosis. *Pediatr Rev* 1998; 19(8):276–279. doi:10.1542/pir.19-8-276
2. Bisno AL. Acute pharyngitis. *N Engl J Med* 2001; 344(3):205–211. doi:10.1056/NEJM200101183440308
3. Syms MJ, Birkmire-Peters DP, Holte MR. Incidence of carcinoma in incidental tonsil asymmetry. *Laryngoscope* 2000; 110(11):1807–1810. doi:10.1097/00005537-200011000-00006
4. Galioto NJ. Peritonsillar abscess. *Am Fam Physician* 2017; 95(8):501–506.
5. Rea TD, Russo JE, Katon W, Ashley RL, Buchwald DS. Prospective study of the natural history of infectious mononucleosis caused by Epstein-Barr virus. *J Am Board Fam Pract* 2001; 14(4):234–242. pmid:11458965
6. Hoagland RJ. Infectious mononucleosis. *Prim Care* 1975; 2(2): 295–307. pmid:1046252
7. Monem SA, O'Connor PF, O'Leary TG. Peritonsillar abscess and infectious mononucleosis: an association or a different presentation of the same condition. *Ir Med J* 1999; 92(2):278–280. pmid:10360113
8. Gayer G, Zandman-Goddard G, Kosych E, Apter S. Spontaneous rupture of the spleen detected on CT as the initial manifestation of infectious mononucleosis. *Emerg Radiol* 2003; 10(1):51–52. doi:10.1007/s10140-002-0263-2
9. Nores M, Phillips EH, Morgenstern L, Hiatt JR. The clinical spectrum of splenic infarction. *Am Surg* 1998; 64(2):182–188.
10. Machado C, Melo Salgado J, Monjardino L. The unexpected finding of a splenic infarction in a patient with infectious mononucleosis due to Epstein-Barr virus. *BMJ Case Rep* 2015; 2015:bcr2015212428. doi:10.1136/bcr-2015-212428
11. Gang MH, Kim JY. Splenic infarction in a child with primary Epstein-Barr virus infection. *Pediatr Int* 2013; 55(5):e126–e128. doi:10.1111/ped.12143
12. Becker JA, Smith JA. Return to play after infectious mononucleosis. *Sports Health* 2014; 6(3):232–238. doi:10.1177/1941738114521984

Address: Nicholas L. Kensey, DO, Department of Internal Medicine, Kent Hospital, 455 Toll Gate Road, Warwick, RI 02886; nkensey@brown.edu